

Relive Surgery

Protesi anatomica stemless

Lorenzo Castellani

IFCA Villa Ulivella Firenze



**CHIRURGIA
ARTICOLARE**

DOTT. LORENZO CASTELLANI



Anamnesi

- Donna 69 anni
- Sana
- Dolore e rigidità della spalla destra dominante da anni
- Deficit di forza associato a dolore
- Difficoltà nelle ADL



Dr. Corso Vercellotti
Chirurgo Ortopedico di Spalla
Prof. E. Castoldi

D

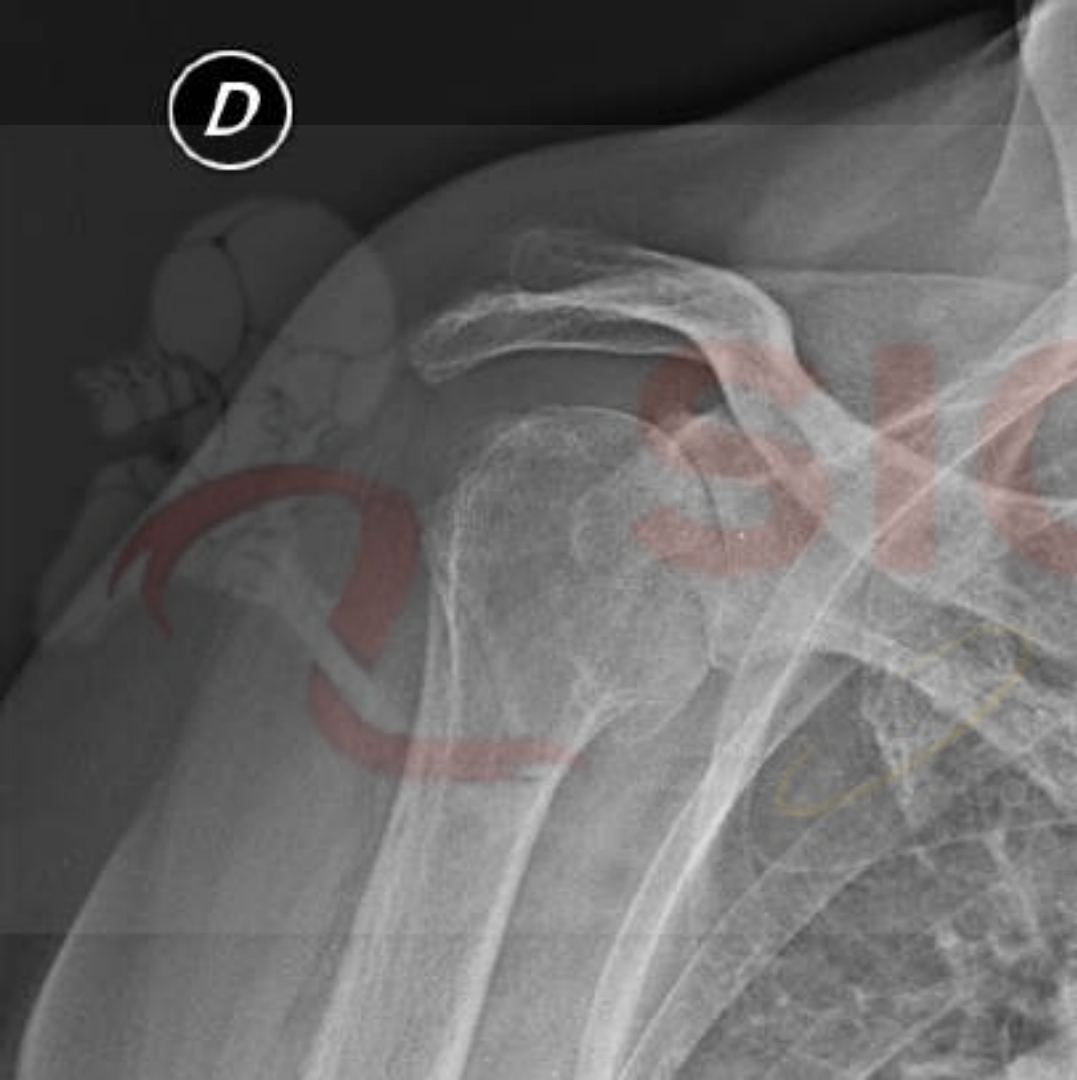

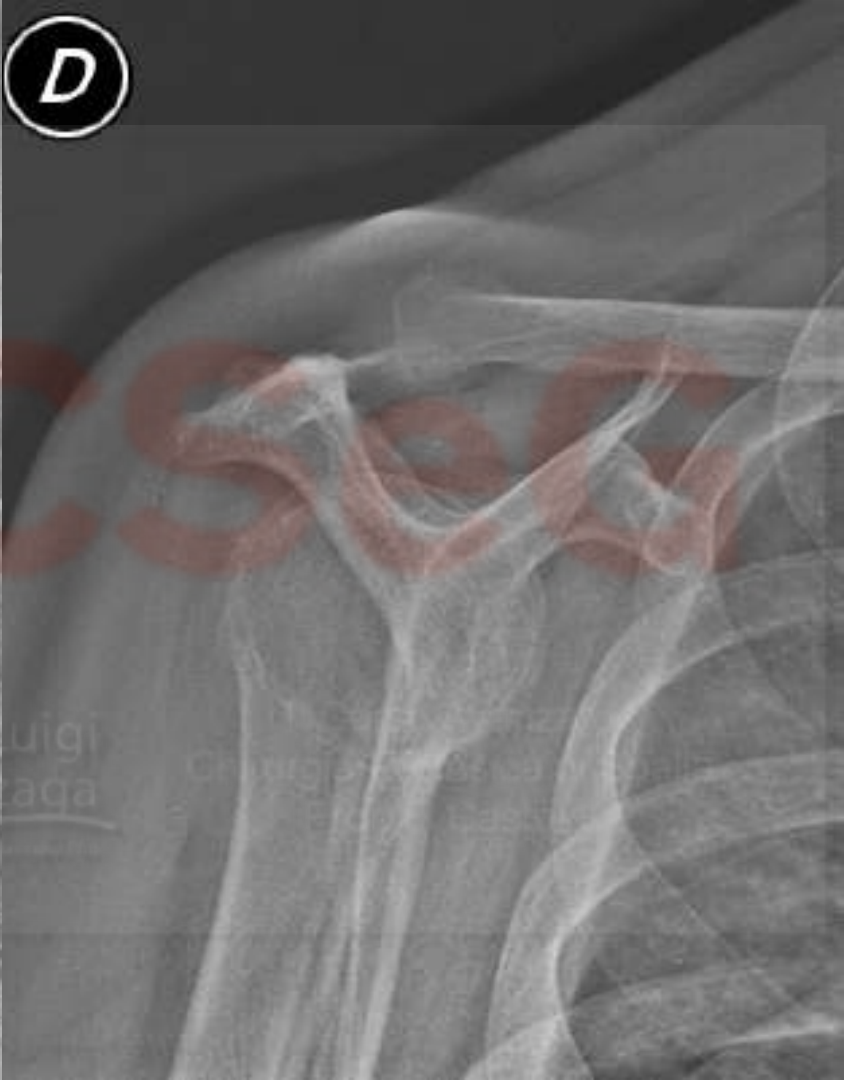

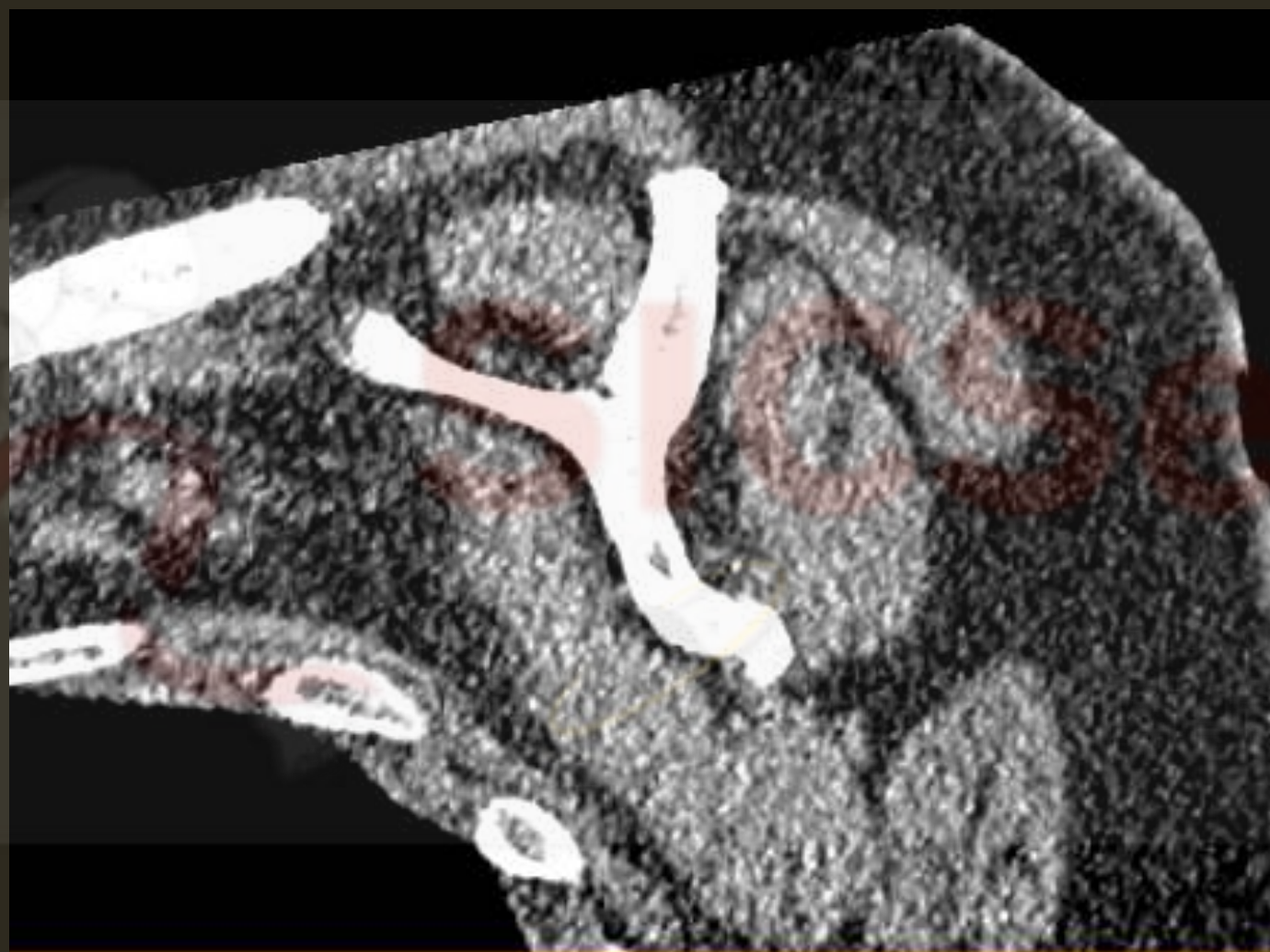

anzato
ica di Spalla
astoldi



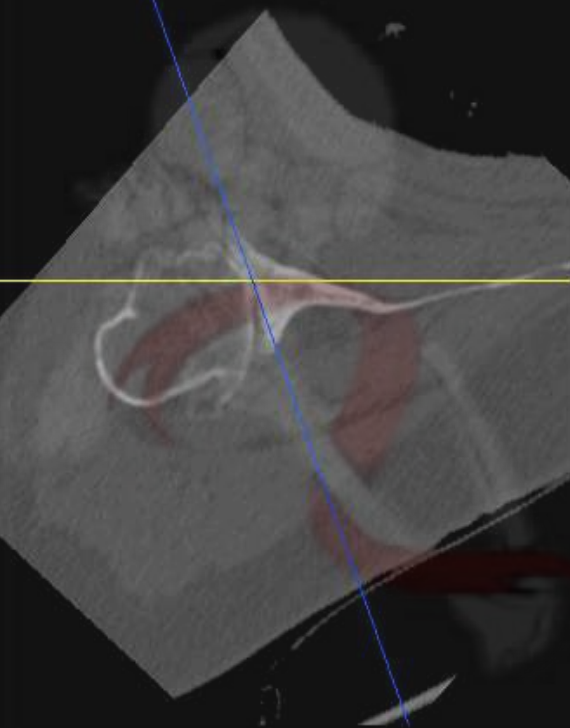

Glenoid retroversion: **23°**



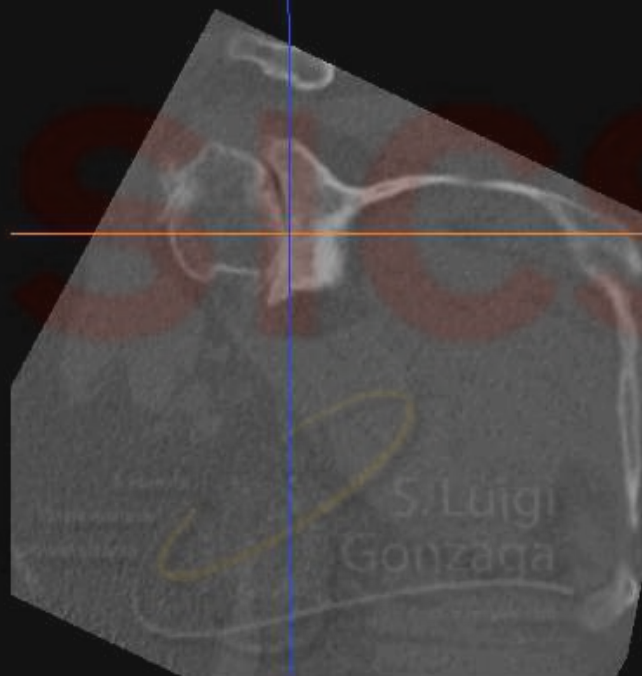

Glenoid inclination sup: **4°**



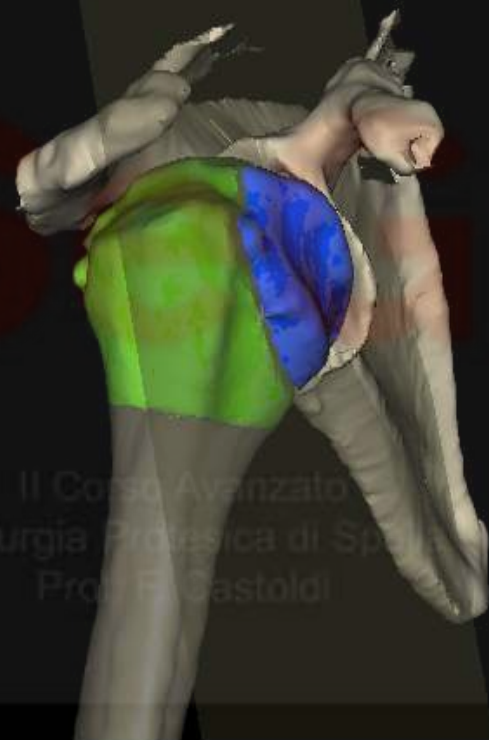

Posterior humerus subluxation: **83 %**

Possibilità chirurgiche

- Endoprotesi anatomica +
Ream & Run
- Protesi anatomica totale
 - Nessuna correzione glena +
Plicature capsula posteriore
 - Ream asimmetrico
 - Innesto osseo
 - Glene Asimmetriche
- Protesi inversa

Silvio
Gonzaga

Dr. Giuseppe Montebello
Chirurgo Ortopedico di Spalla
P.O. E. Castelli





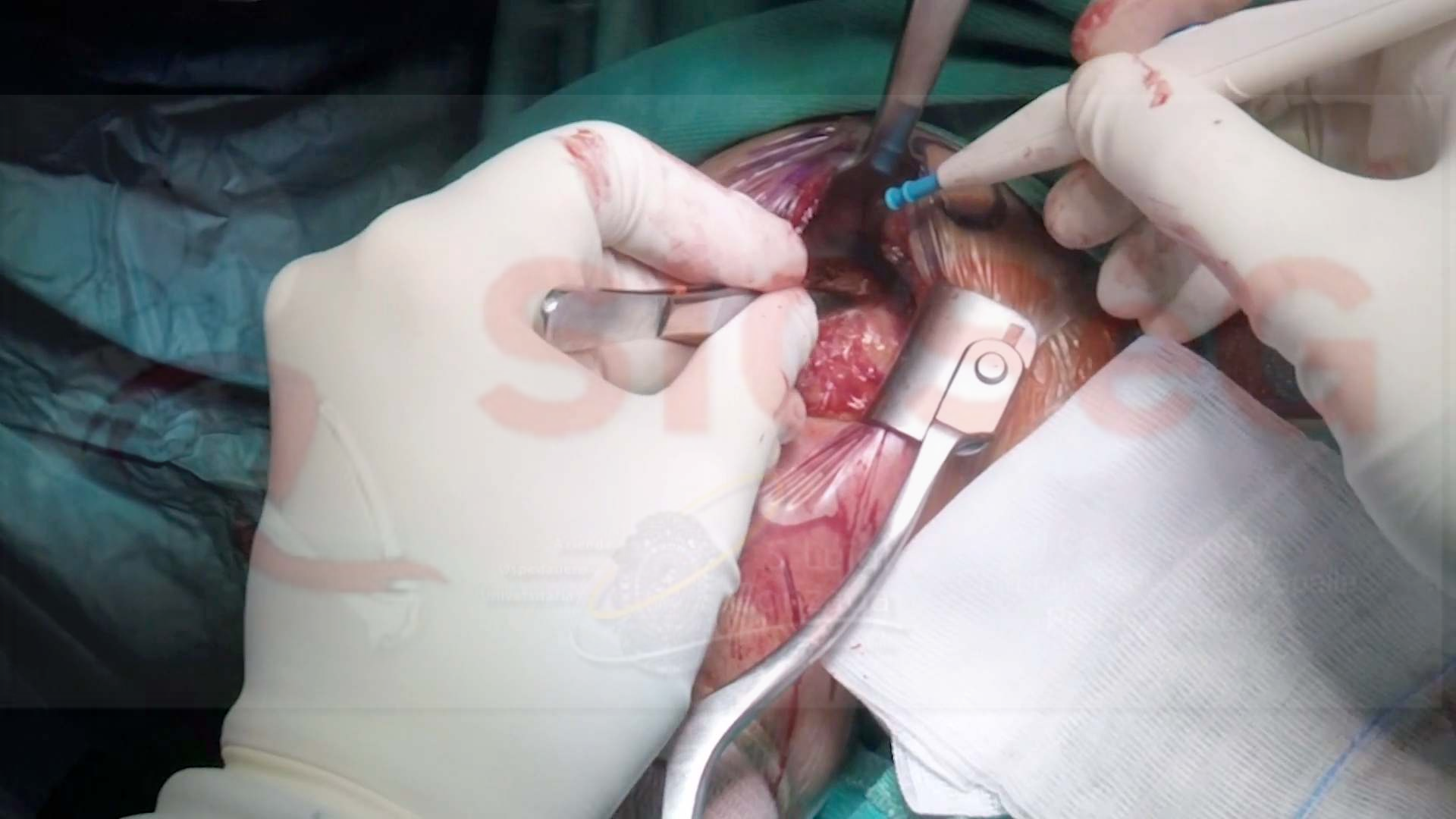

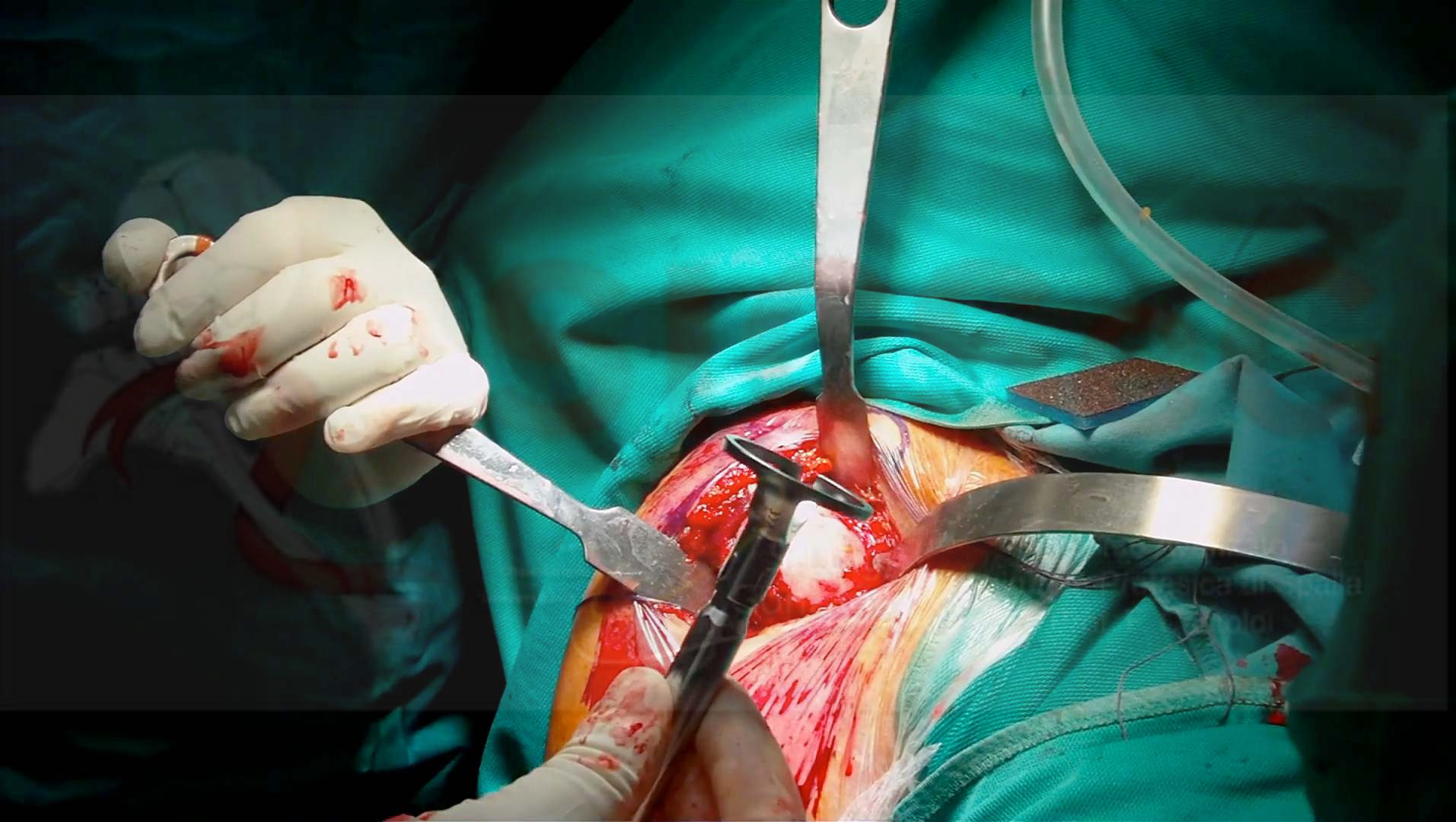

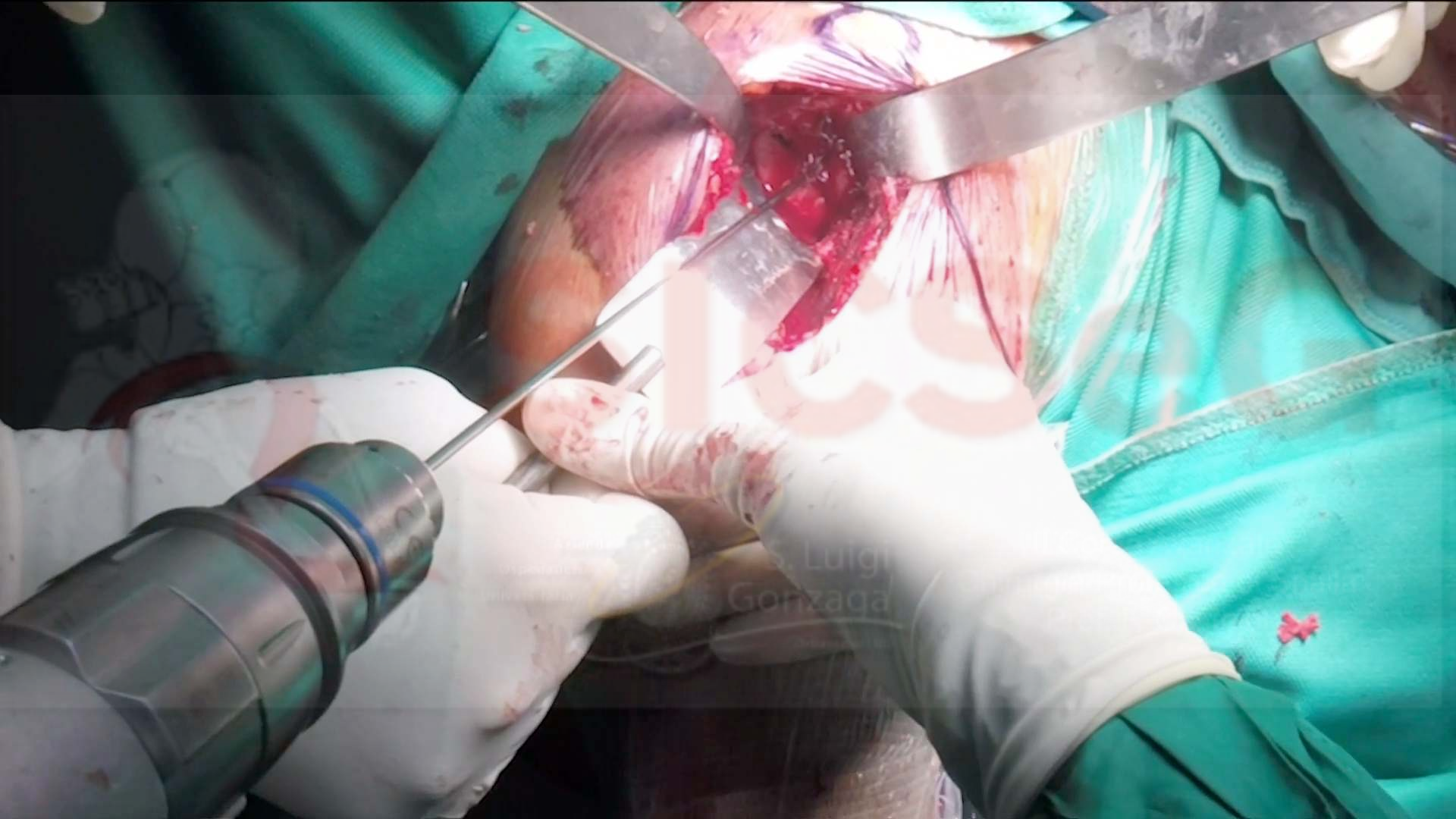

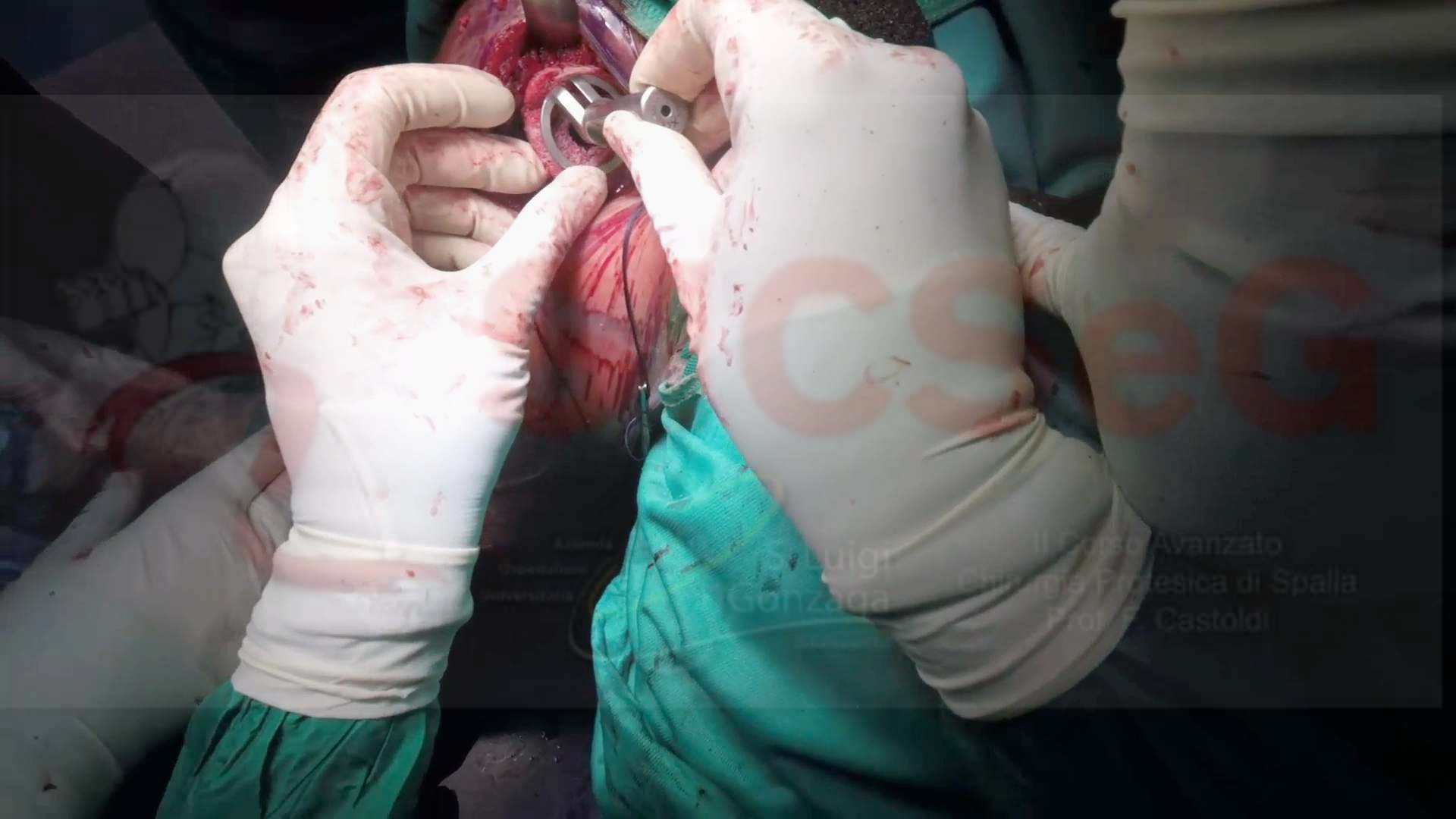

Azienda
Ospedaliera
universitaria

Luigi
Gonzaga

Il Corso Avanzato
Chirurgia Protetica di Spalla
Prof. F. Castoldi

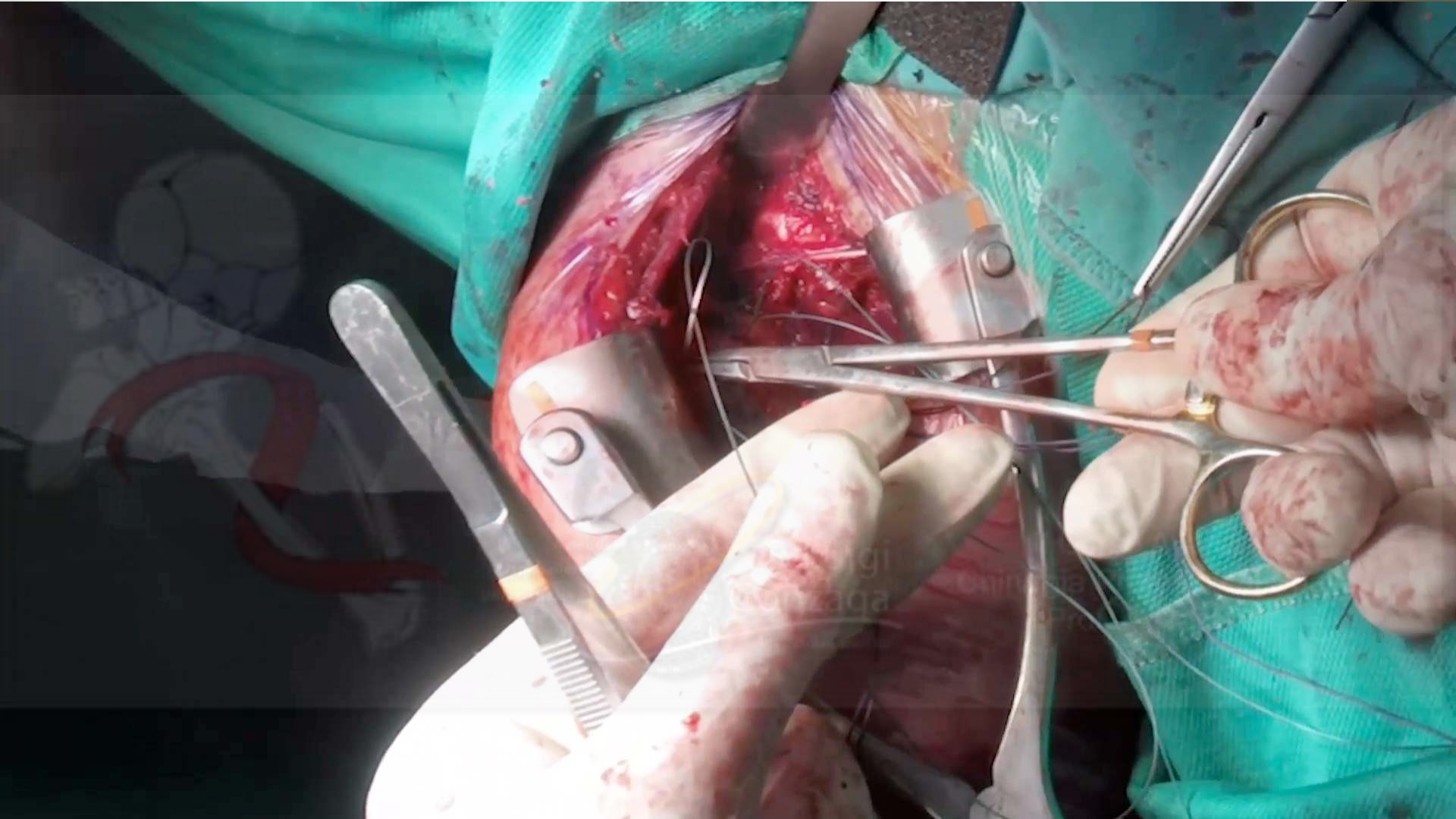

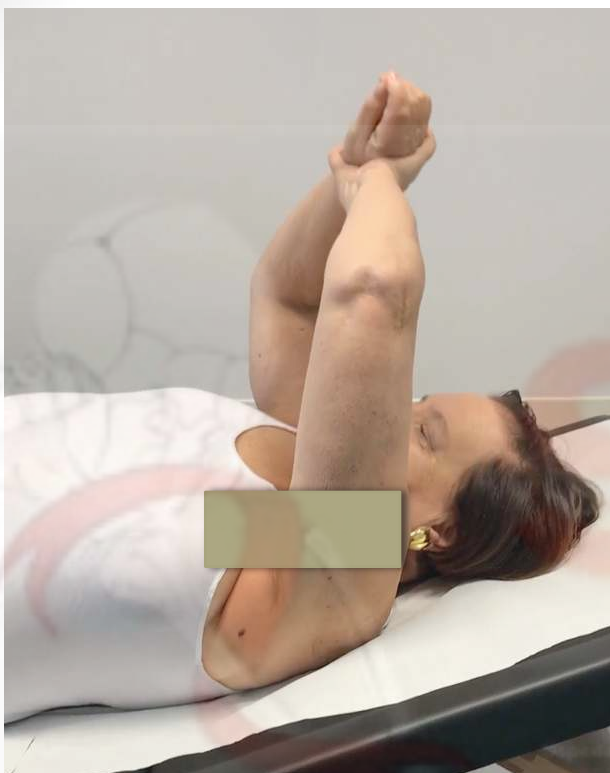

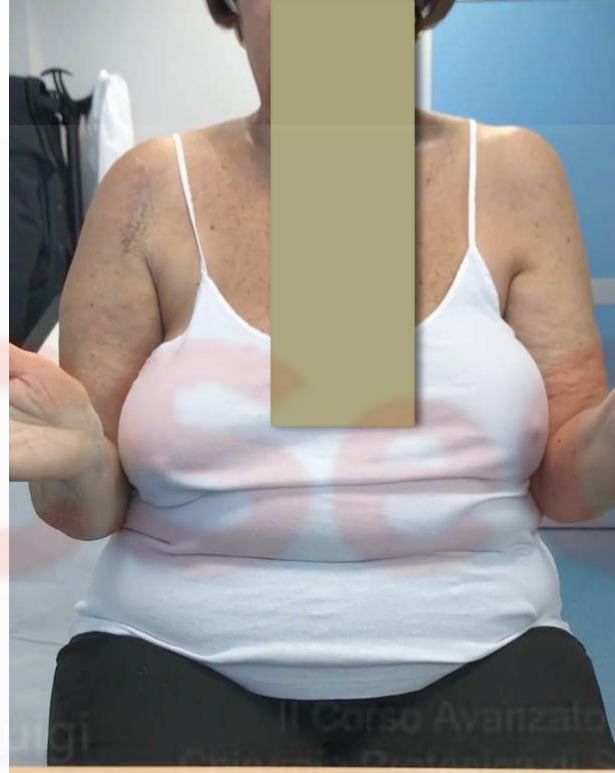

Controllo clinico
1 mese postop



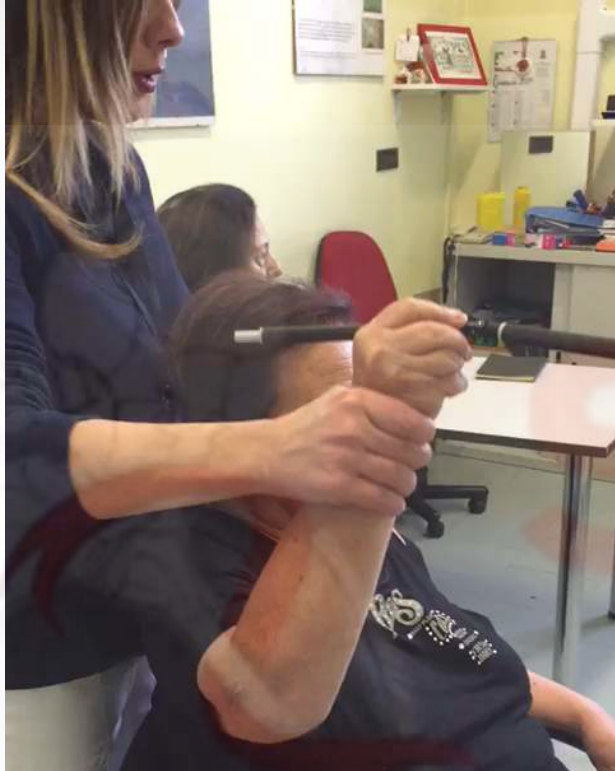

Rieducazione motoria
45 giorni



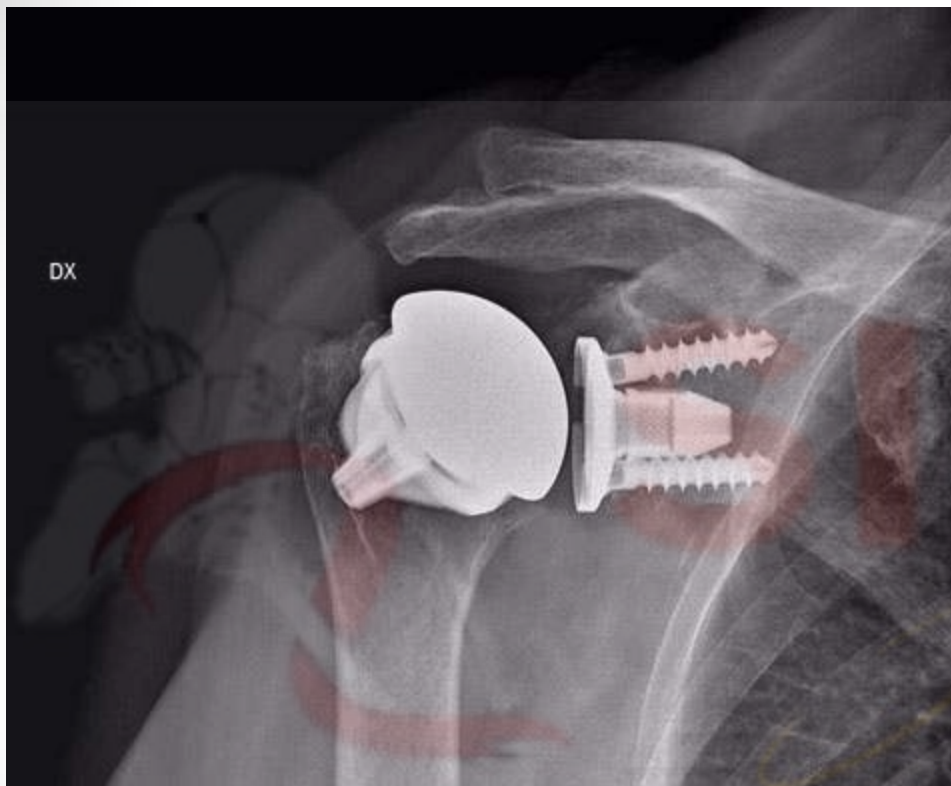

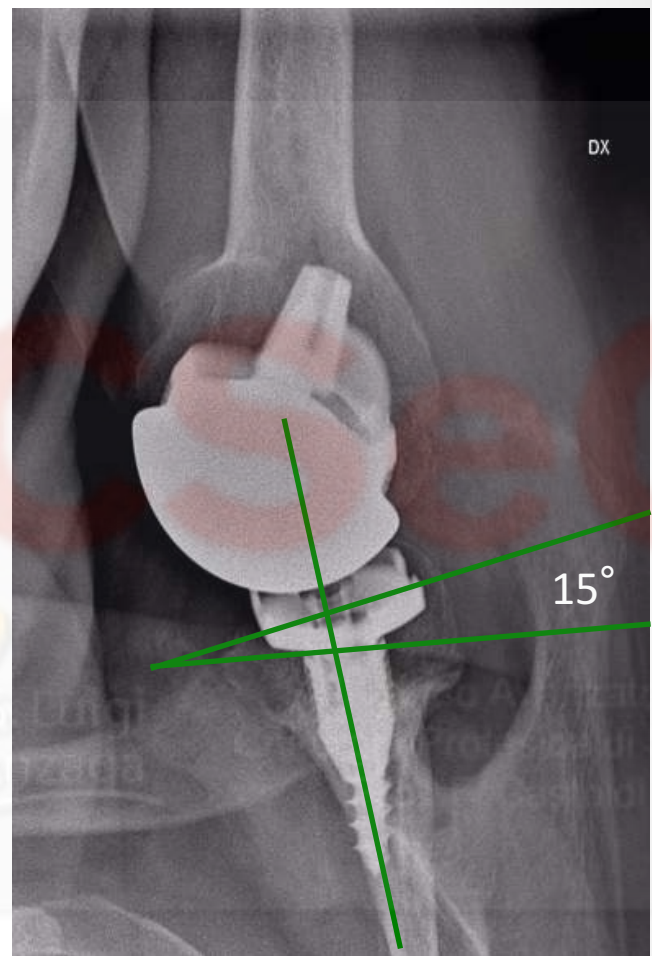

Controllo Radiografico
3 mesi



Grazie

Lorenzo Castellani

SICS e G

Ateneo
della
Università



Silvio
Gonzaga

Università

Il Corso Avanzato
Chimica Prototica di Spalla
Prof. E. Castaldi