CASO CLINICO 8

- » uomo di 64 anni
- » FdRCV: ipertensione diabete
- » Sintomi: dispnea
- » TERAPIA: BETA BLOCCO-ACE-LASIX
- » ematochimici ok



ECG



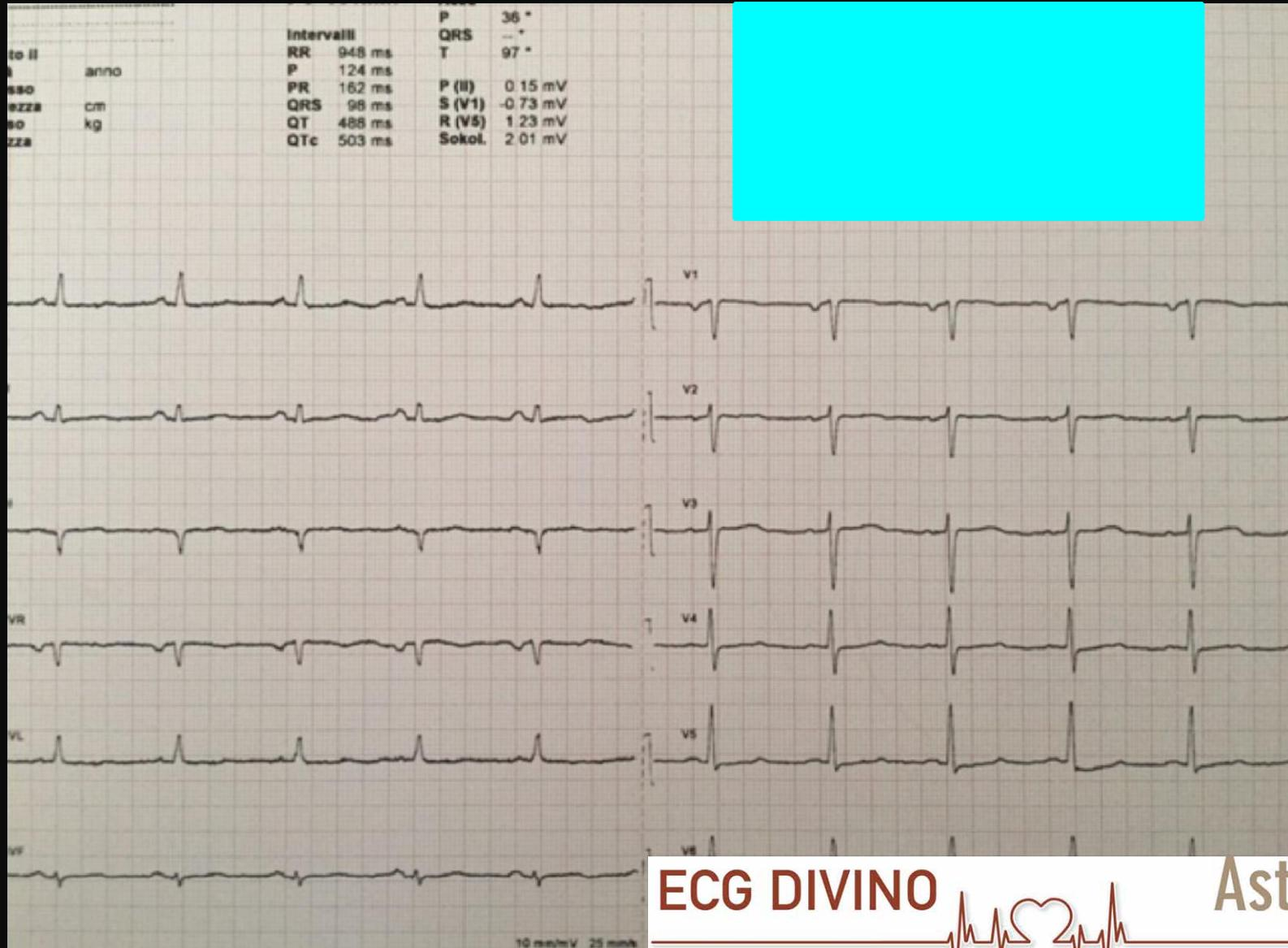

ECG DIVINO

Asti



ECOCARDIOGRAMMA

ECG DIVINO



Asti

HOLTER



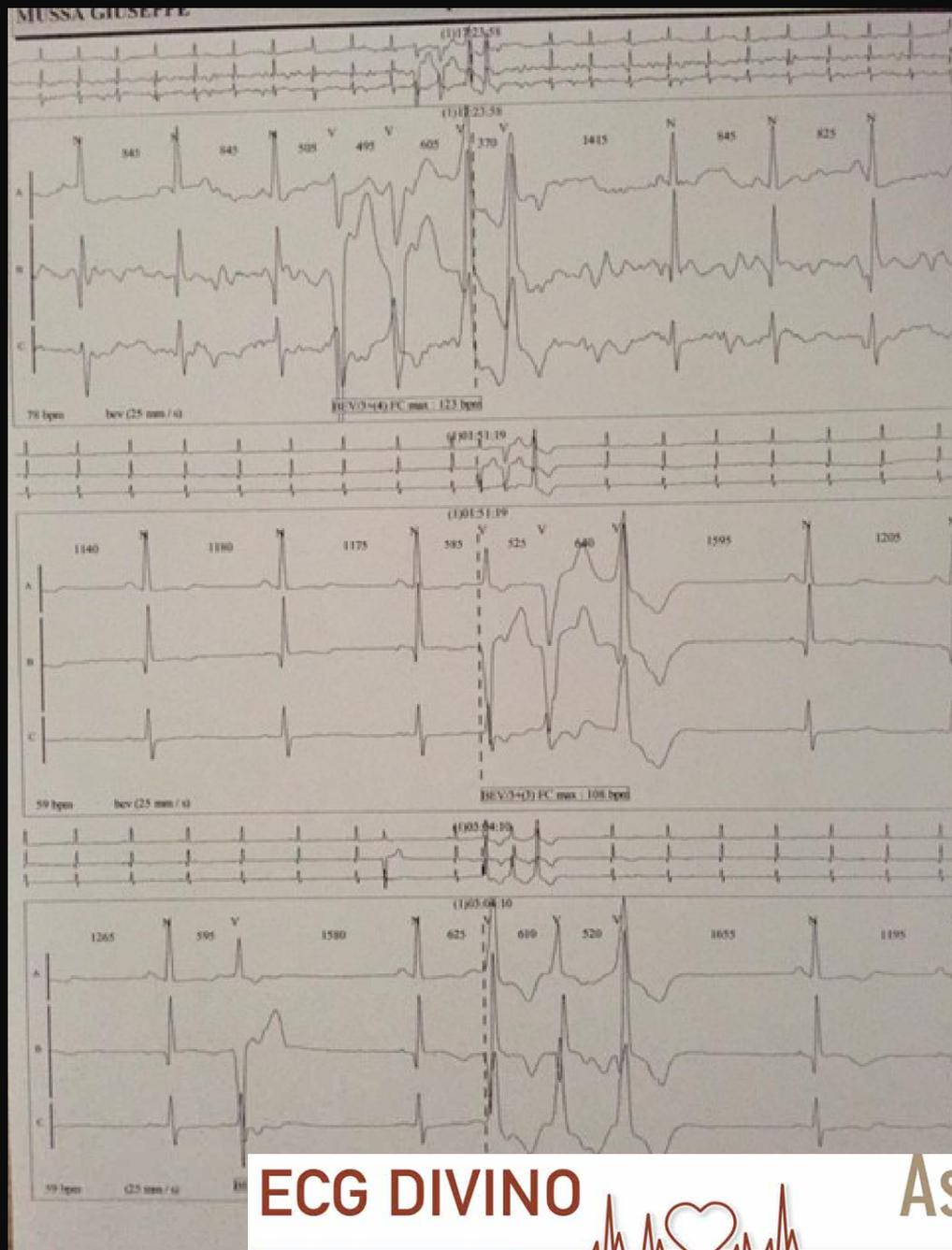

ECG DIVINO

Asti

CASO CLINICO 8 bis

- » uomo di 75 anni
- » FdRCV: ipertensione, diabete
- » Sintomi: dispnea
- » TERAPIA: BETA BLOCCO-ACE-LASIX
- » ematochimici ok



ECG



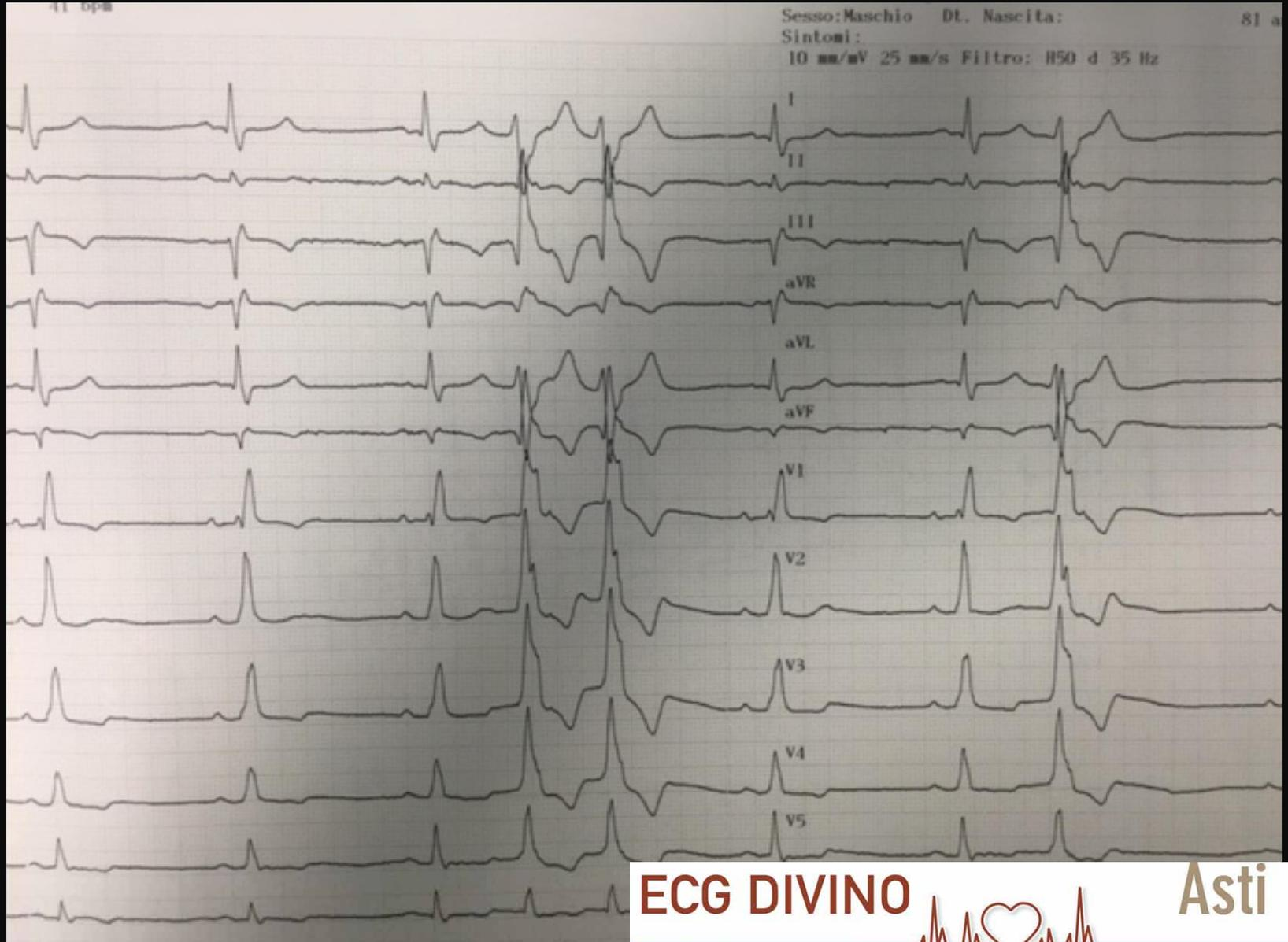

ECG DIVINO

Asti



ECOCARDIOGRAMMA

ECG DIVINO



Asti

QUESTI PAZIENTI SONO UGUALI?

SI
NO



COSA FARESTI?

- » potenziare terapia medica
- » test da sforzo
- » coronarografia



CORO

ECG DIVINO



Asti



ECG DIVINO



Asti



ECG DIVINO



Asti



ECG DIVINO



Asti

QUESTI PAZIENTI SONO UGUALI?

SI
NO



COSA AVRETE FATTO?

- » RIVASCOLARIZZAZIONE CDX
- » ICD SUBITO
- » CRT-D A ENTRAMBI
- » CRT-D ALL'8 bis
- » TERAPIA MEDICA
- » RICERCA ISCHEMIA
- » TERAPIA MEDICA



RMN CON ADENOSINA

ECG DIVINO



Asti

ECOSTRESS

ECG DIVINO

Asti

COSA AVRETE FATTO?

- » RIVASCOLARIZZAZIONE CDX
- » ICD SUBITO
- » CRT-D A ENTRAMBI
- » CRT-D ALL'8 bis
- » TERAPIA MEDICA
- » RICERCA ISCHEMIA
- » TERAPIA MEDICA

ECG DIVINO



Asti



ECG DIVINO



Asti



ECG DIVINO



Asti



ECG DIVINO



Asti

ECG DIVINO



Asti

HOLTER

Durata Totale : (1)00:01:04 (0.1%)		1/ a (1)00:49:20 RR = 1805ms
1/ a (1)23:43:52 : 41bpm (1)00:00:32		2/ a (1)03:35:28 RR = 1750ms
2/ a (1)03:21:56 : 43bpm (1)00:00:11		3/ a (1)23:56:28 RR = 1745ms
3/ a (1)23:46:35 : 44bpm (1)00:00:10		
EPISODI VENTRICOLARI :		
BATTITI ECTOP. :		BI & TRIGEMIN. : 1485 & 464
Isolati : 23176 26.0 %		TACHICARDIA : 0
Coppie : 2351 2.6 %		Durata Totale : (1)07:33:59
Salve : 388 0.4 %		1/ a (1)21:17:22 : Durata : (1)00:05:41
Totale : 29109		2/ a (1)20:56:24 : Durata : (1)00:03:28
		3/ a (1)21:12:58 : Durata : (1)00:03:14
EPISODI SOPRAVENTRICOLARI :		
BATTITI ECTOP. :		BI & TRIGEMIN. : 0 & 0
Isolati : 110 0.1 %		TACHICARDIA : 0
Coppie : 2 0.0 %		INSTABILITA' RR : 1
Salve : 3 0.0 %		Durata Totale : (1)00:00:38 (0.0%)
Totale : 127		1/ a (1)11:34:46 : Durata : (1)00:00:38
COMMENTI		
Ritmo sinusale morfologia BBdx, normale variazione della frequenza cardiaca in base al ciclo nictemerale e all'attività fisica		
110 extrasistoli sopraventricolari singole, due coppie, tre brevi lembi di tachicardia atriale		
23176 extrasistoli ventricolari polimorfe (una morfologia prevalente) isolate, non precoci, 2351 coppie, 388 lembi di tachicardia ventricolare di 3 massimo 5 complessi		
Non alterazioni significative del tratto ST		
Non aritmie ipocinetiche		
Nulla di significativo in diario		
Dott. Maura Giglio		

ECG DIVINO



Asti

ID:

Nome: Magolino

2016 16:32

Sesso: Maschio Dt. Nascita:

81 anni

cm kg mmHg

Farmacici:

Sintomi:

Anamnesi:

Freq. ventr. 49 bpm

Int. PR ms

Dur. QRS ms

Int. QT/QTc ms

Assi P/QRS/T -

Amp. RV5/SV1 mV

Amp. RV5+SV1 mV

Approv. da:

10 mm/mV 25 mm/s Filtro: 050 d 35 Hz

10 mm/mV



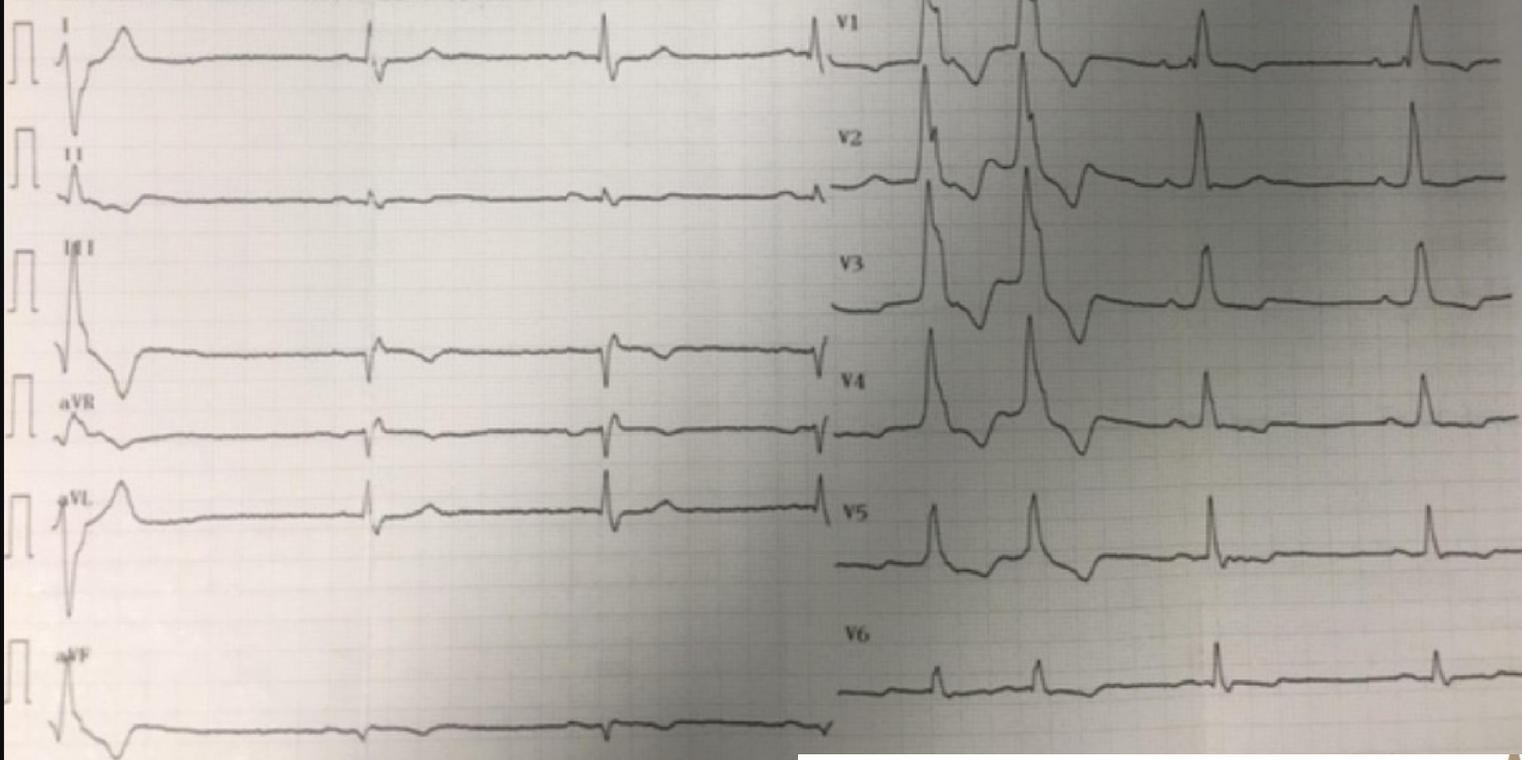

ECG DIVINO

Asti



COSA AVRETE FATTO?

- » TERAPIA MEDICA
- » ICD MONOCAMERALE
- » ICD BICAMERALE
- » CRT-D A ENTRAMBI
- » CRT-D ALL'8 bis
- » ABLAZIONE



COSA AVRETE FATTO?

- » ICD MONOCAMERALE
- » ICD BICAMERALE
- » CRT-D A ENTRAMBI
- » CRT-D ALL'8 bis
- » ABLAZIONE





25.0 mm/sec



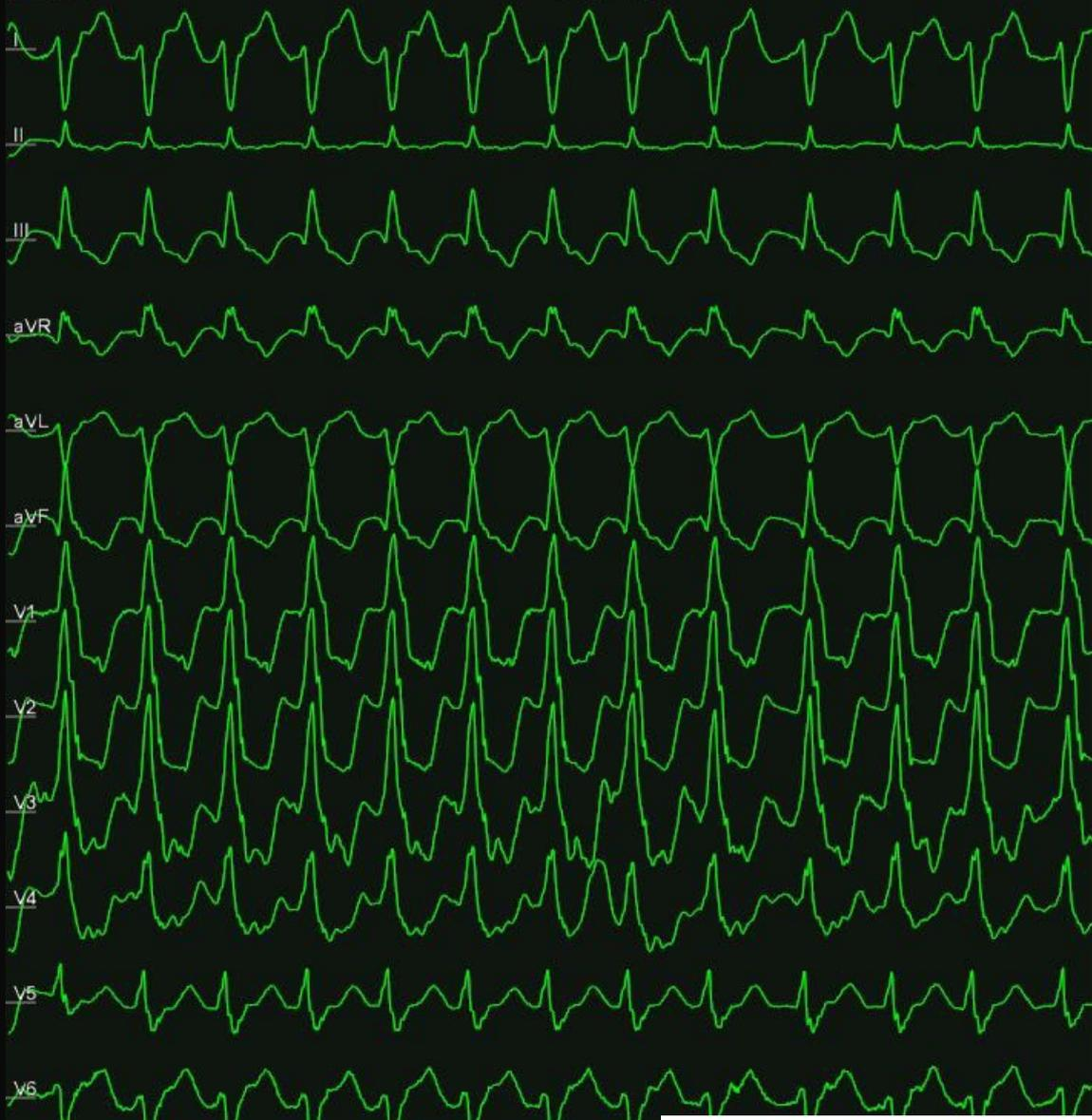

53 sec 54 sec 55 sec 56 sec

ECG DIVINO



Asti

4-1-1-E... (37, 0) Resp

Correlations: Unmatched Matched

-136 ms LAT -43 ms



Force



T.Time



Acquisition

Correlation

PM/IS Correlation Table

#	PM Name	IS:5
1558	PM:53	0.913
1560	PM:54	0.977
1563	PM:55	0.912

20



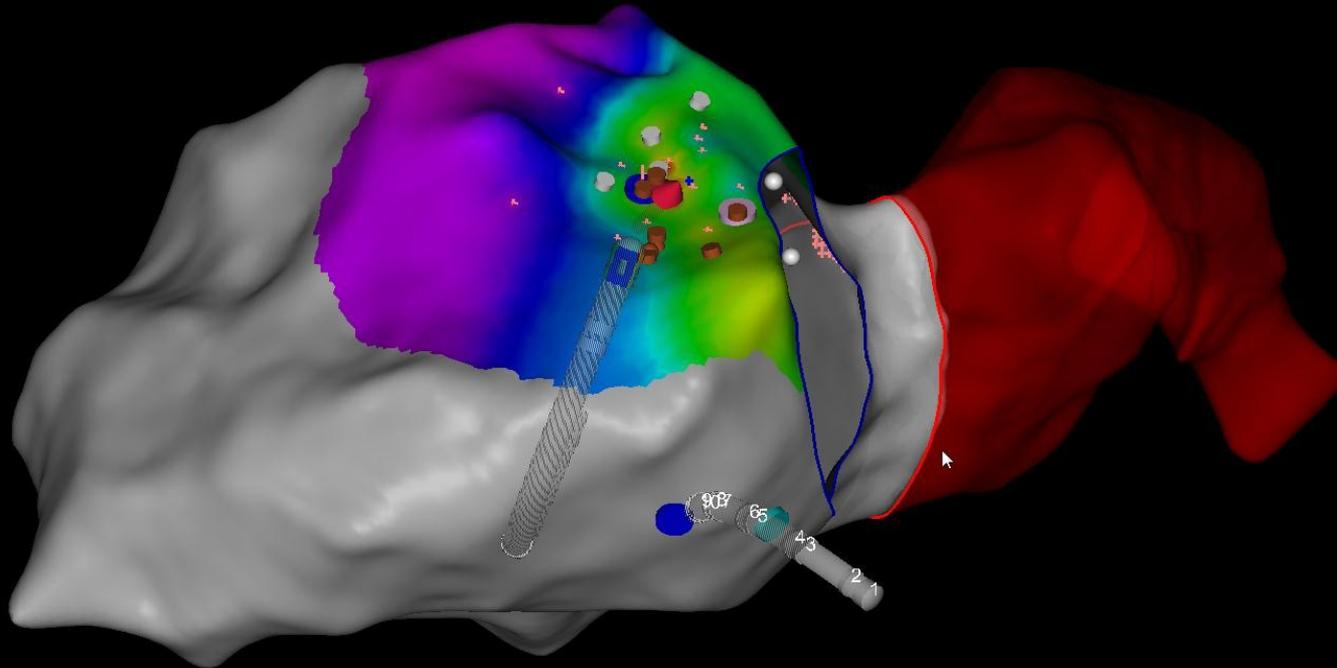

1.21

AP PA LAO RAO LL RL INF SUP



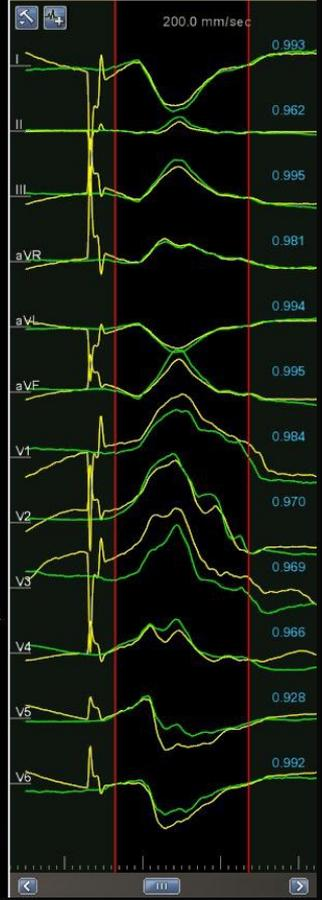

ECG DIVINO



Asti



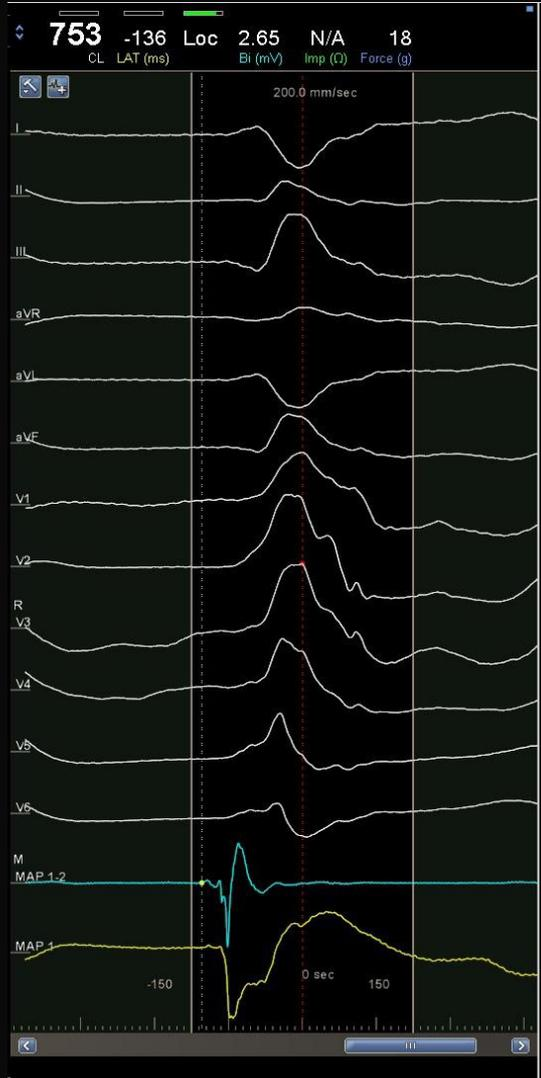

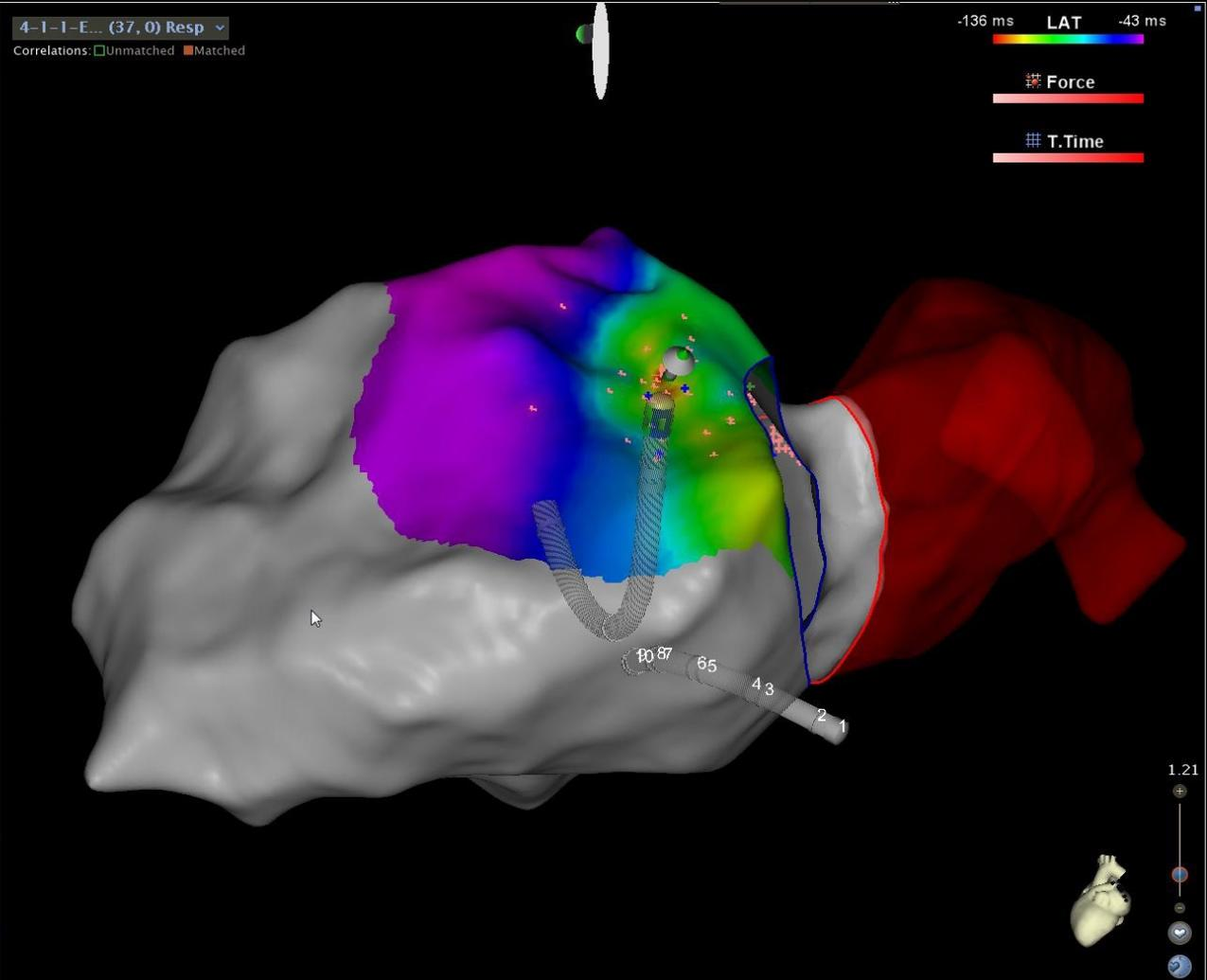

ECG DIVINO

Asti





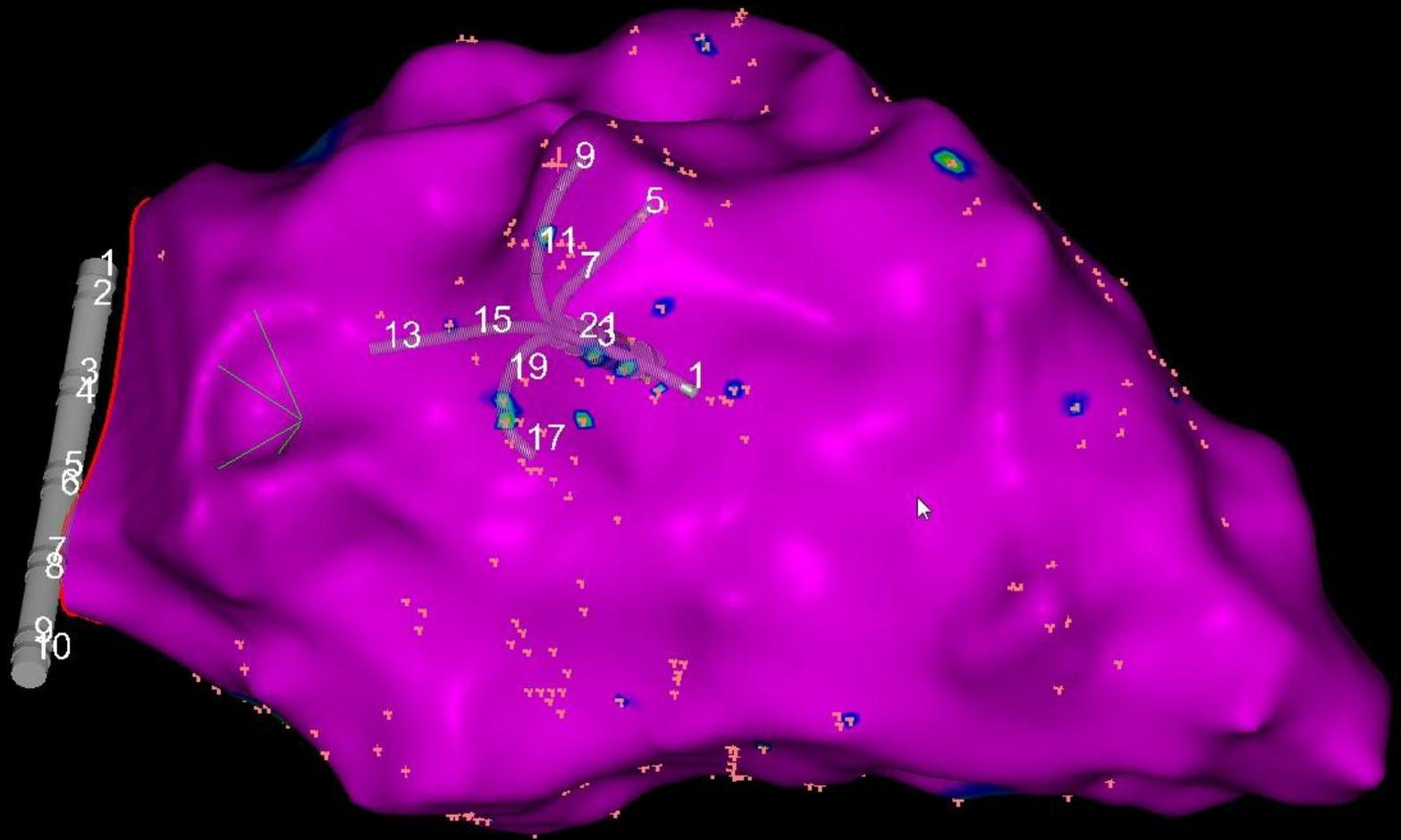

ECG DIVINO



Asti