

CHIRURGIA PROTESICA DI SPALLA

Live and relive surgery

7-8 febbraio 2019



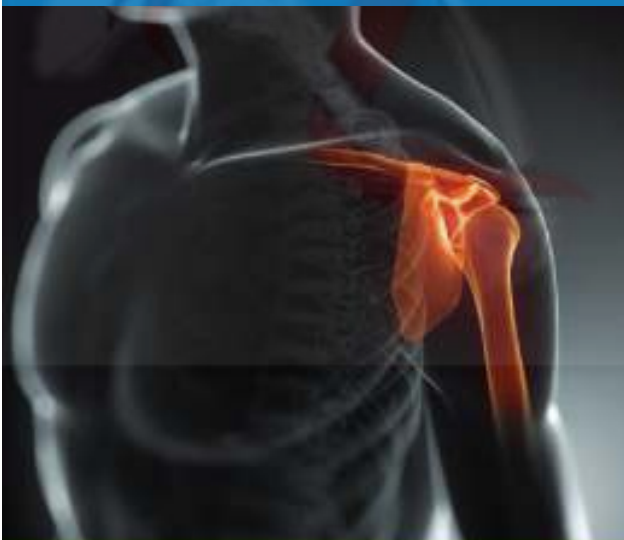

Presidente

Prof. Filippo Castoldi

RELIVE SURGERY: PROTESI INVERSA SU FRATTURA



**A. Marinelli
E. Guerra
R. Rotini**



**Chirurgia Spalla-Gomito
Istituto Ortopedico Rizzoli**



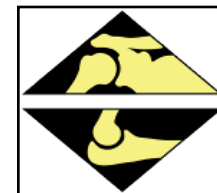

CASO CLINICO: M.D.

Fratt. omero prox.

CHIRURGIA
PROTESICA
DI SPALLA
Live and relive surgery



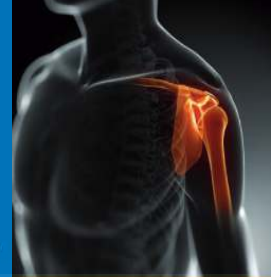

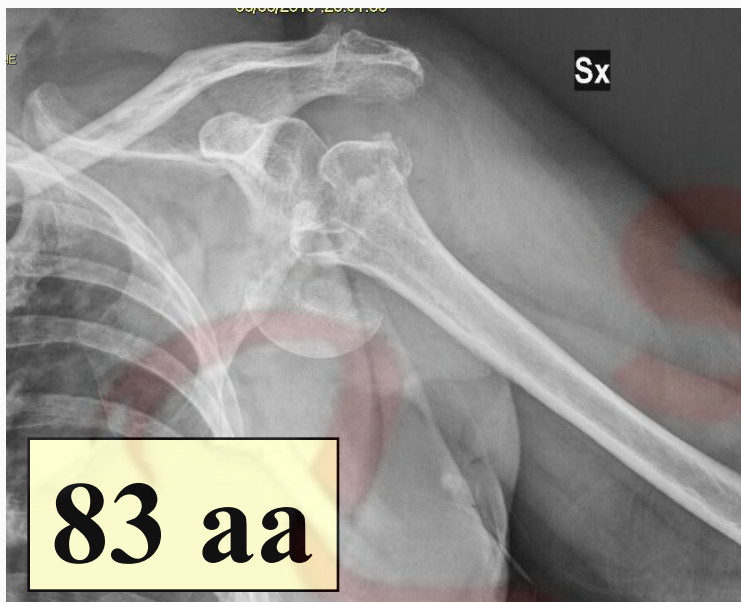

70 kg- 149 cm; BMI: 31



Ipertensione
Depressione
Ipotiroidismo
Calcolosi biliare

Cardiospirina
Metoprololo
Serenase
Tavor
Ursacol
Eutirox



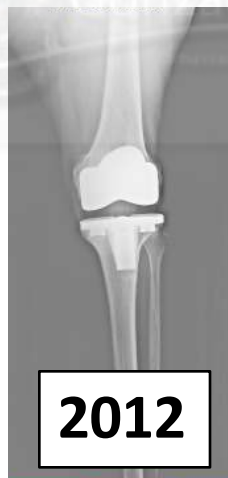

ASA 3

CASO CLINICO: M.D.

Fratt. omero prox.

CHIRURGIA
PROTESICA
DI SPALLA

Live and relive surgery



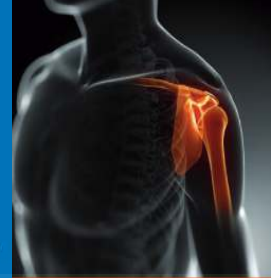

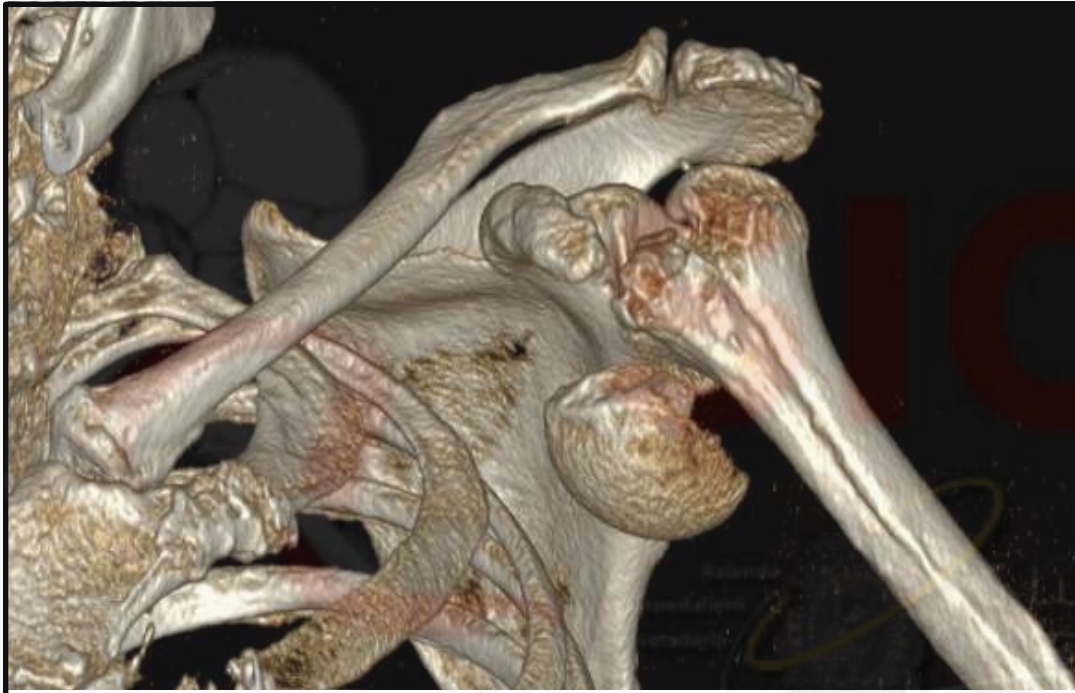

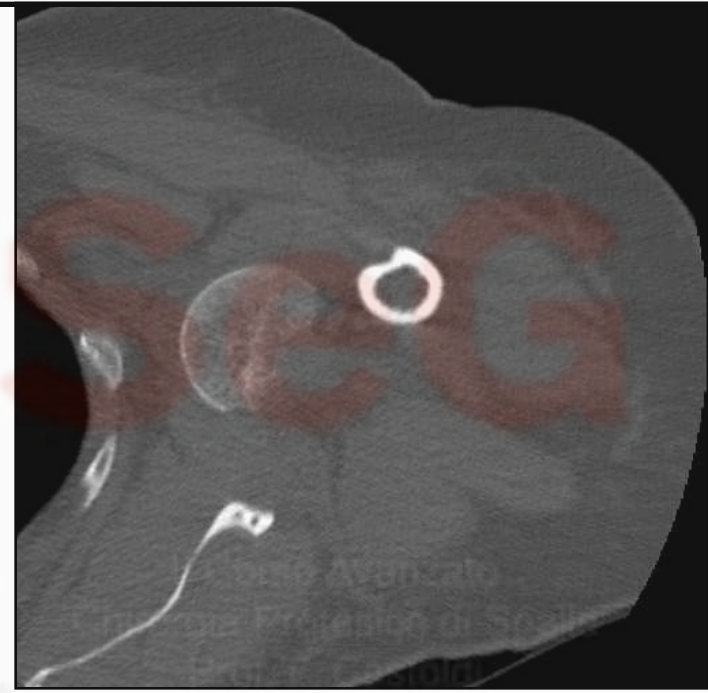

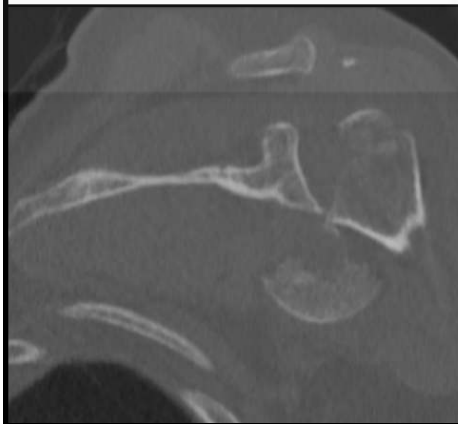

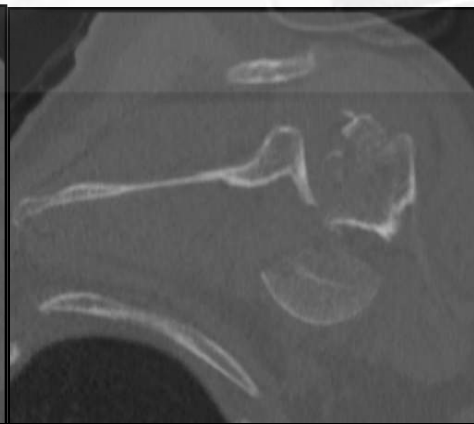

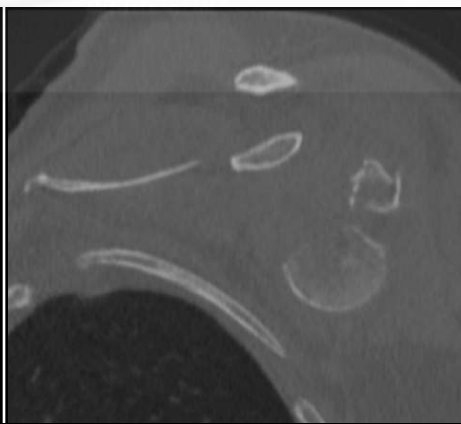

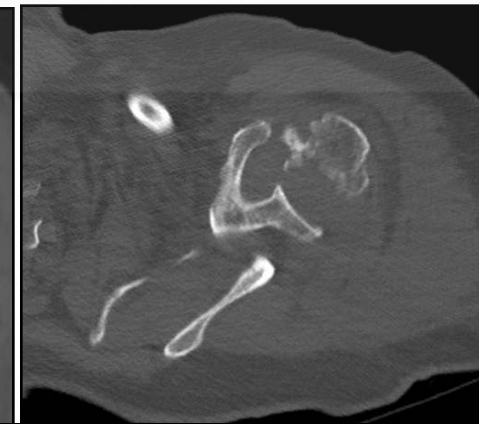

CASO CLINICO: M.D.

Tc Pre-operatoria

CHIRURGIA
PROTESICA
DI SPALLA

Live and relive surgery



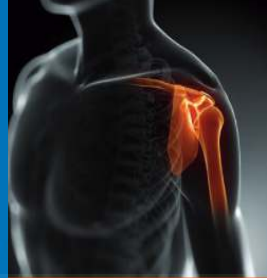

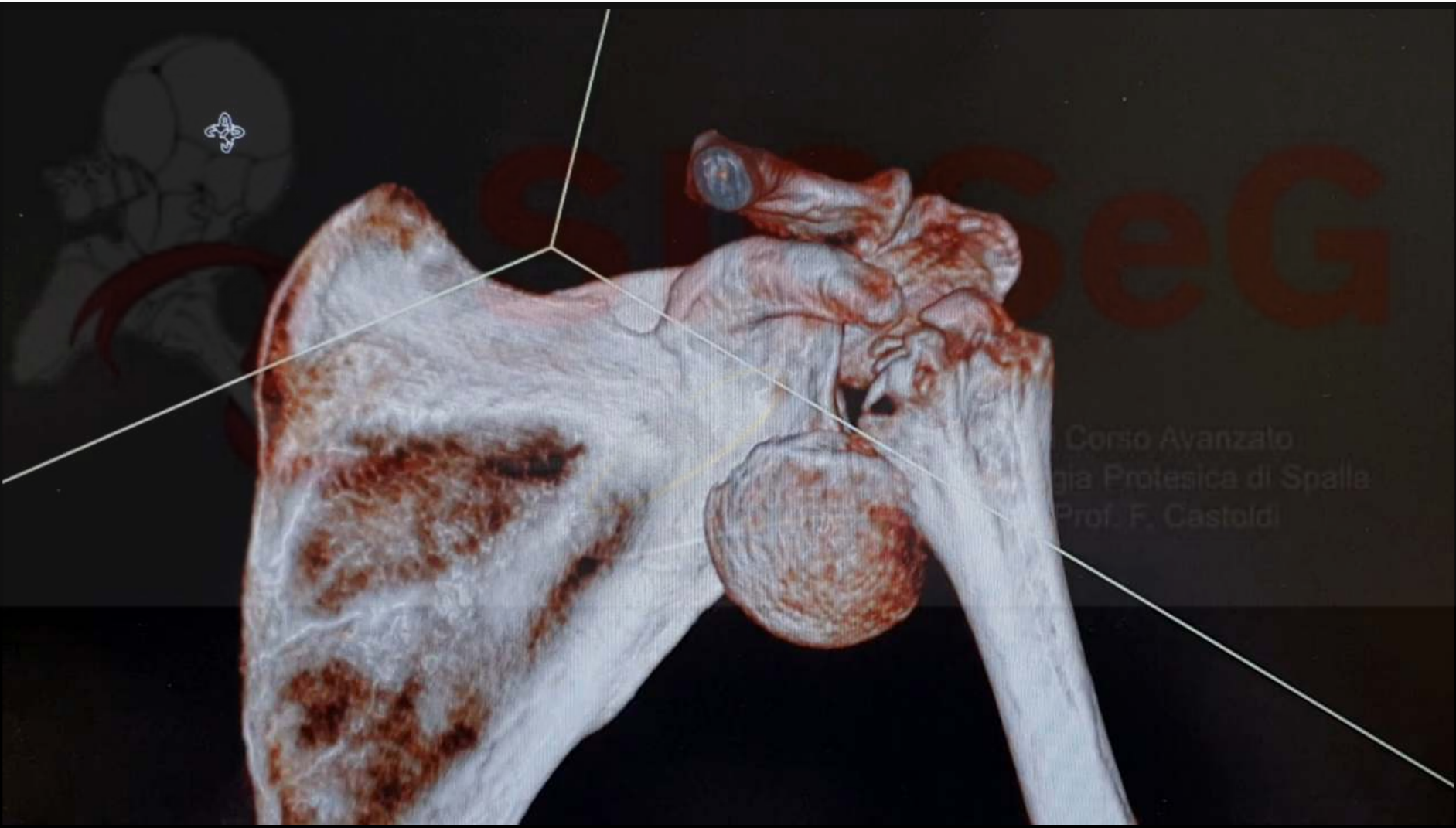

CASO CLINICO: M.D.

Fratt. omero prox.

CHIRURGIA
PROTESICA
DI SPALLA
Live and relive surgery



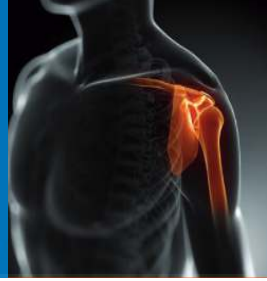

OPZIONI DI TRATTAMENTO

1 ASTENSIONE

ASPORTAZIONE EPIFISI

2



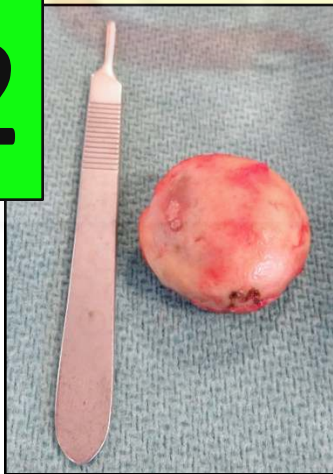

3



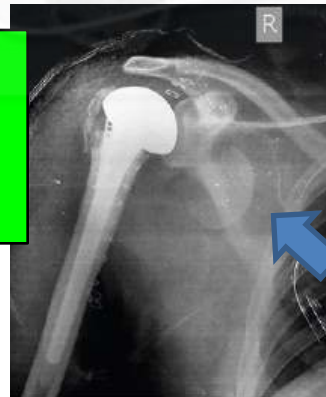

4



5

CASO CLINICO: M.D.

Fratt. omero prox.

CHIRURGIA
PROTESICA
DI SPALLA

Live and relive surgery



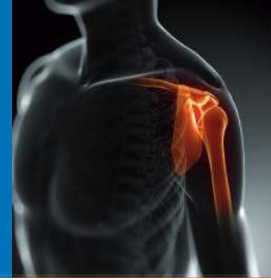

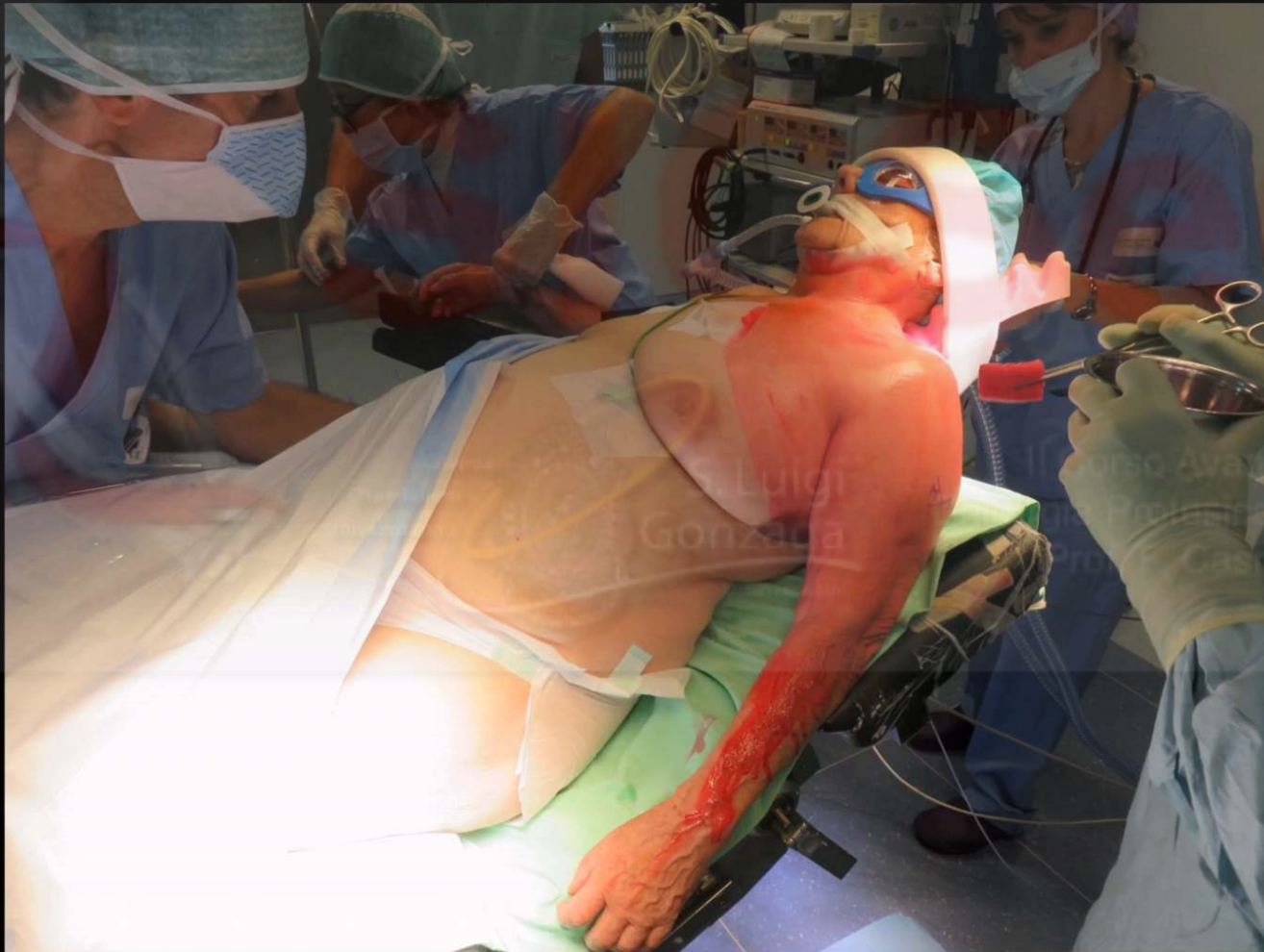

CASO CLINICO: M.D.

Fratt. omero prox.

CHIRURGIA
PROTESICA
DI SPALLA

Live and relive surgery



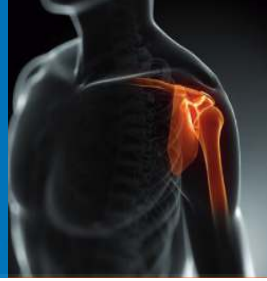

POST-OPERATORIO



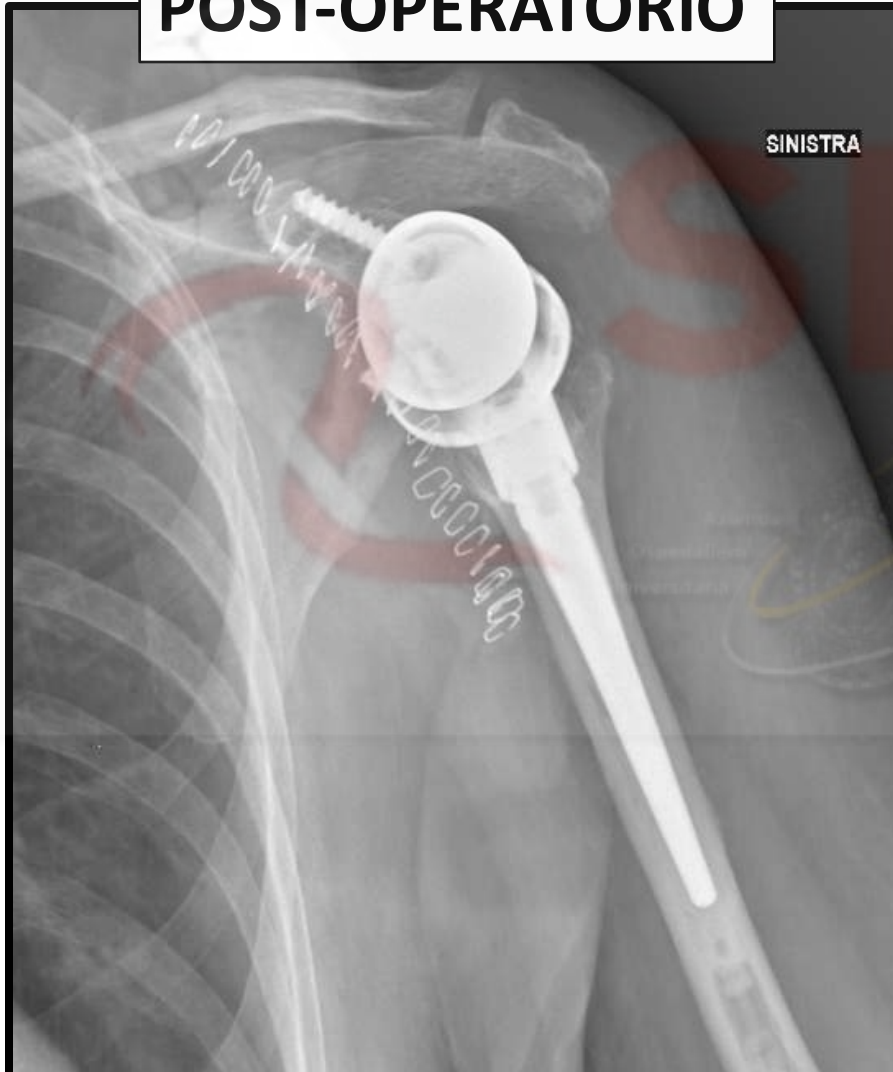

F.U. 4 mesi



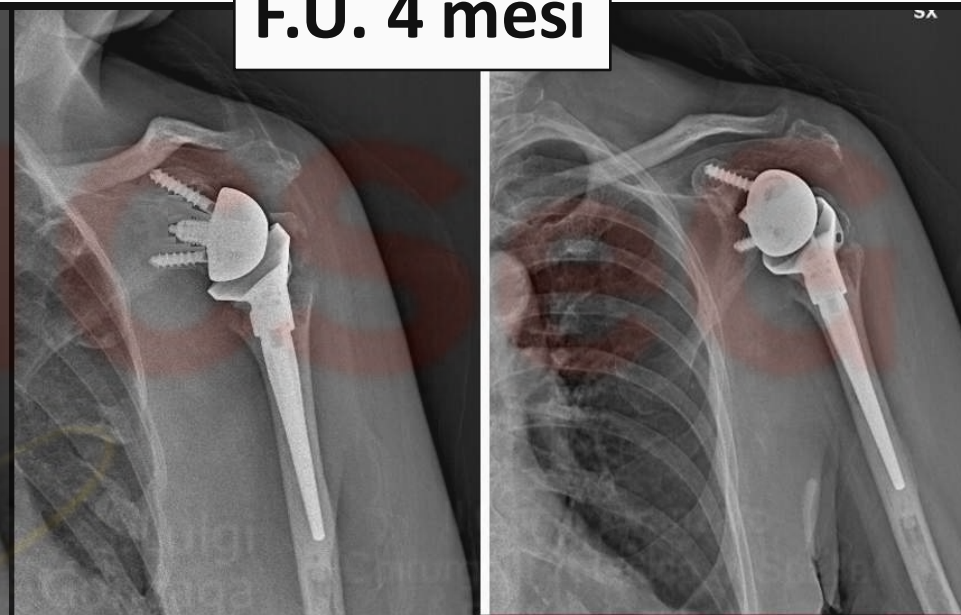

90° anteposizione

50° abduzione

Add-intra: mano gluteo

ER1 : 10° NO DOLORE

GRAZIE



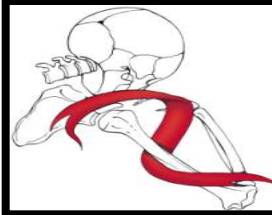

SICSeG

Società Italiana di Chirurgia della Spalla e del Gomito

