

Azienda
Ospedaliero
Universitaria



S. Luigi
Gonzaga
Orbassano (To)



Come mi preparo a un intervento di protesi di spalla?

E. Bellato

*AOU San Luigi Gonzaga – Clinica ortopedica
Università degli Studi di Torino
Direttore: Prof. F. Castoldi*

Indicazioni in elezione



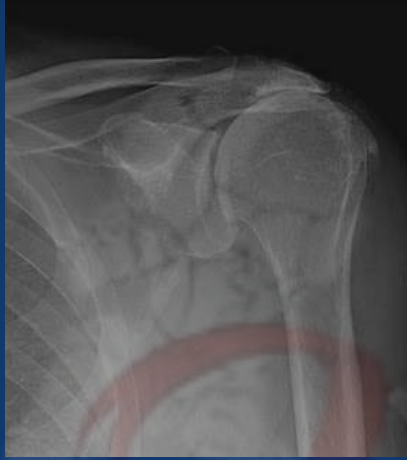

CTA



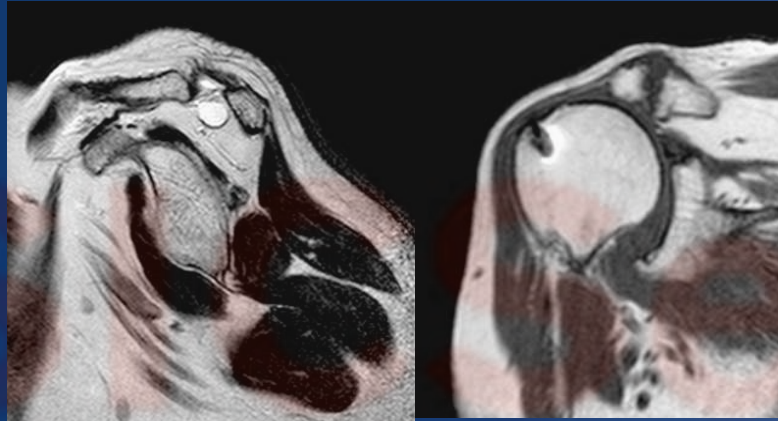

Lesione
massiva

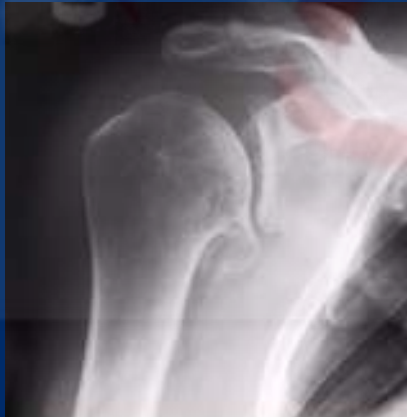

OA

Postumi di
frattura

Rx tradizionale: sempre



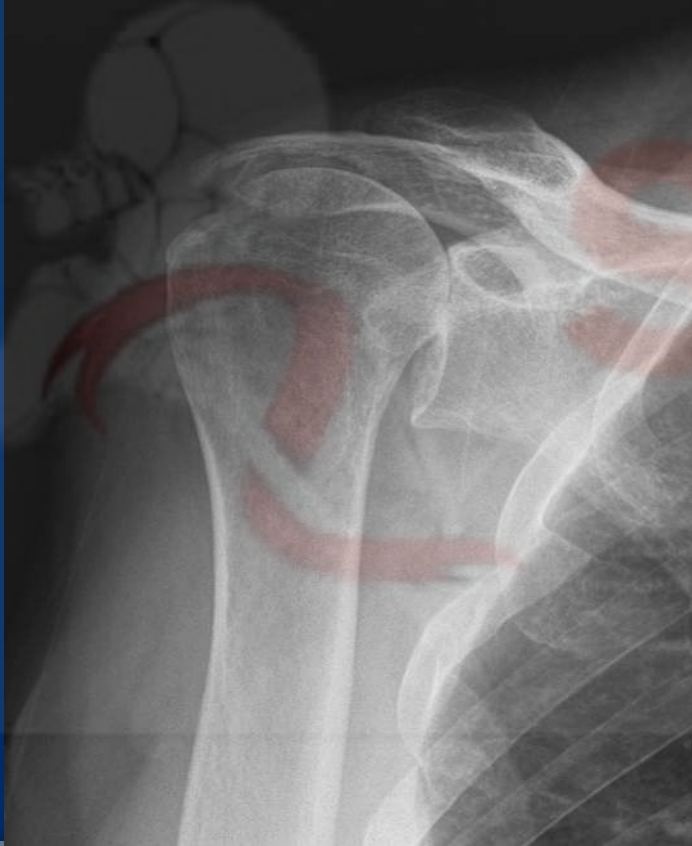

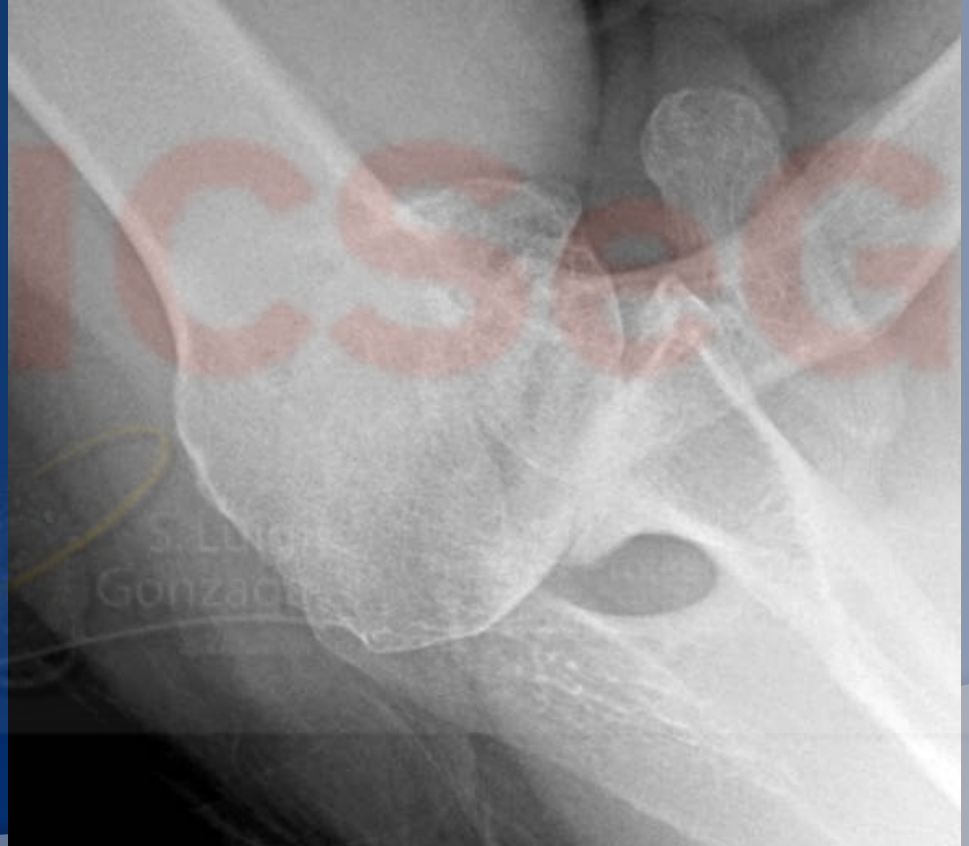

RM? A volte

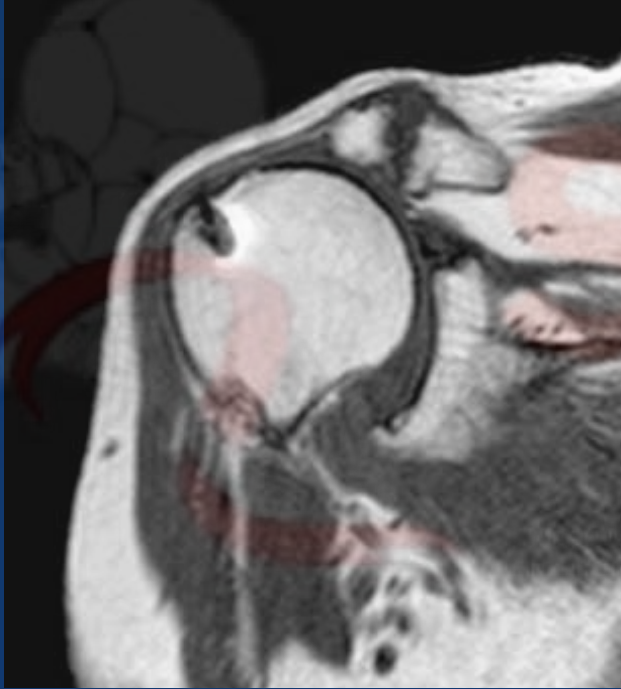

- ◉ Dubbio di indicazione TSA vs RSA
- ◉ Precedenti gesti chirurgici sul deltoide

S. Luigi
Gonzaga

Il Corso Avanzato
Chirurgia Protesica di Spalla
Prof. F. Castoldi

TC preop: sempre

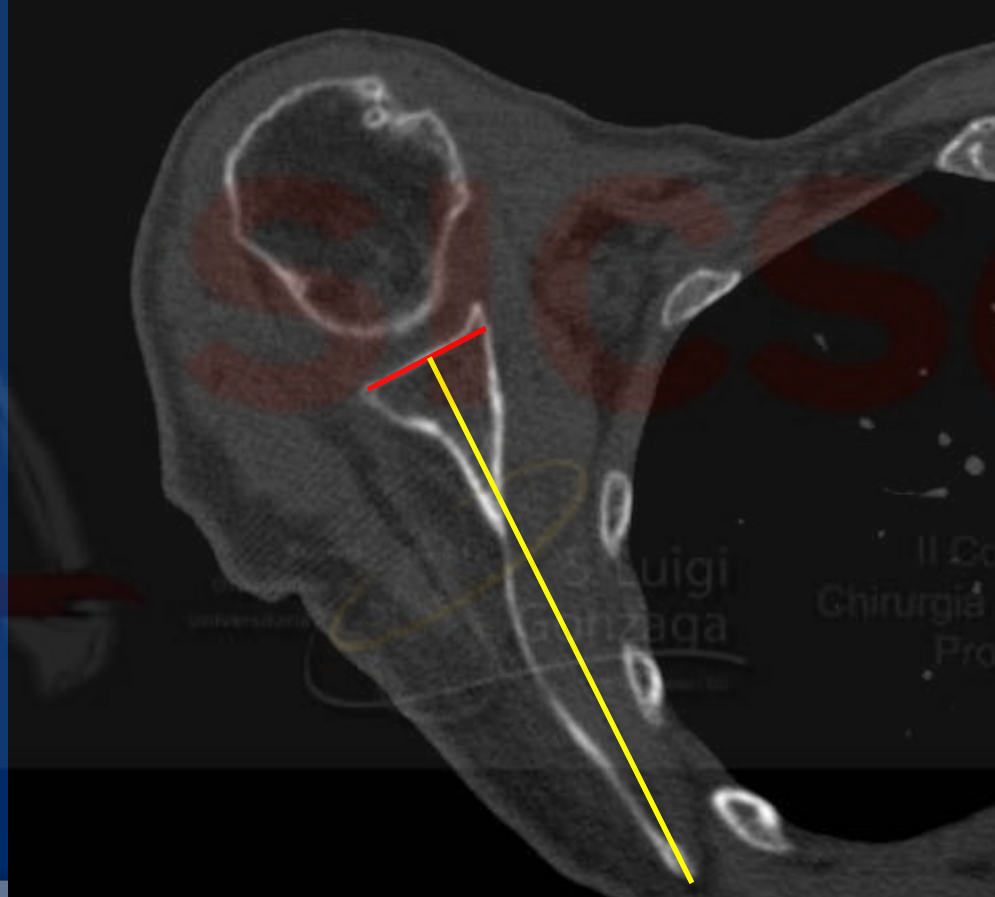

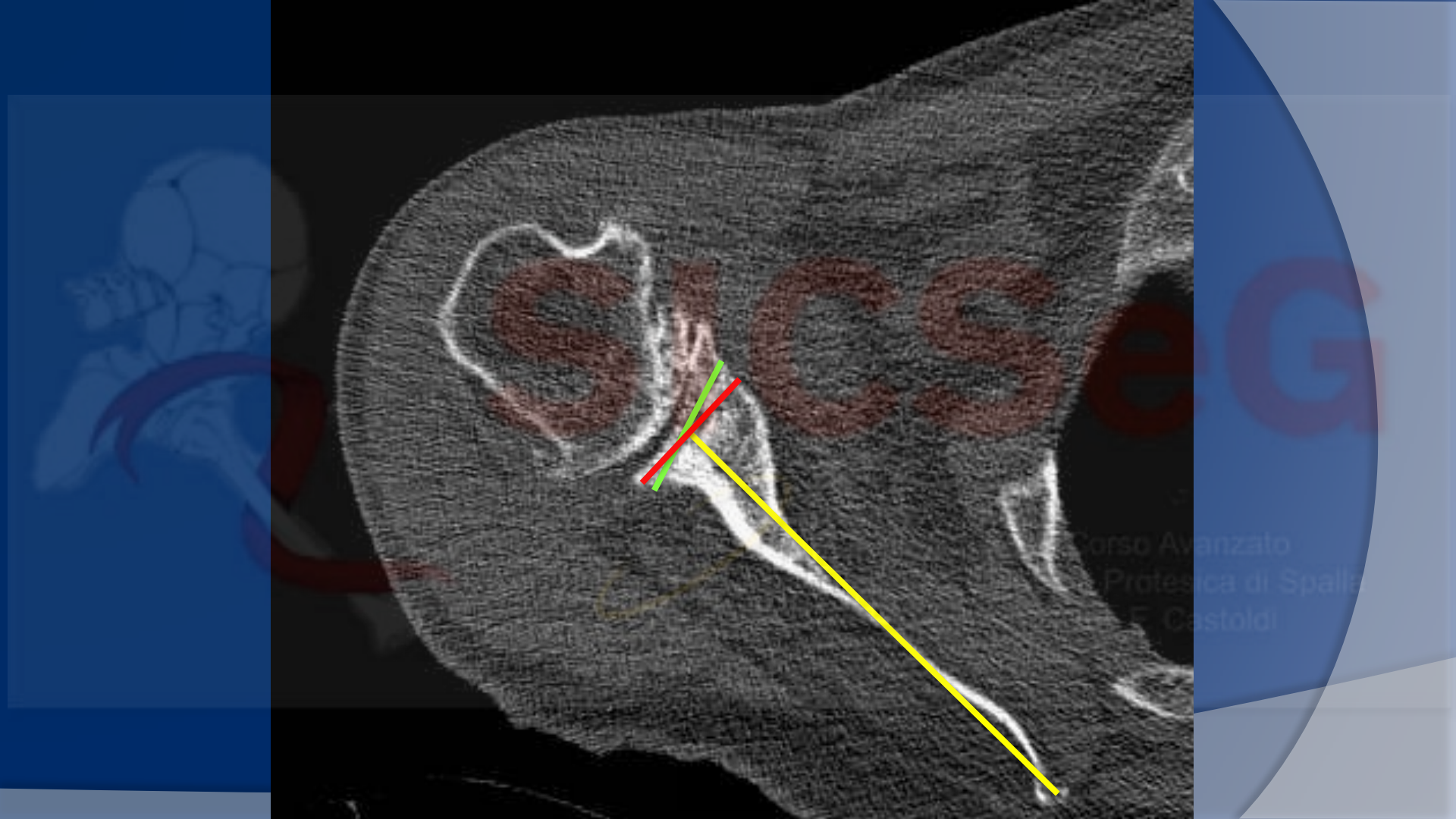

Corso Avanzato
Protesica di Spalla
F. Castoldi





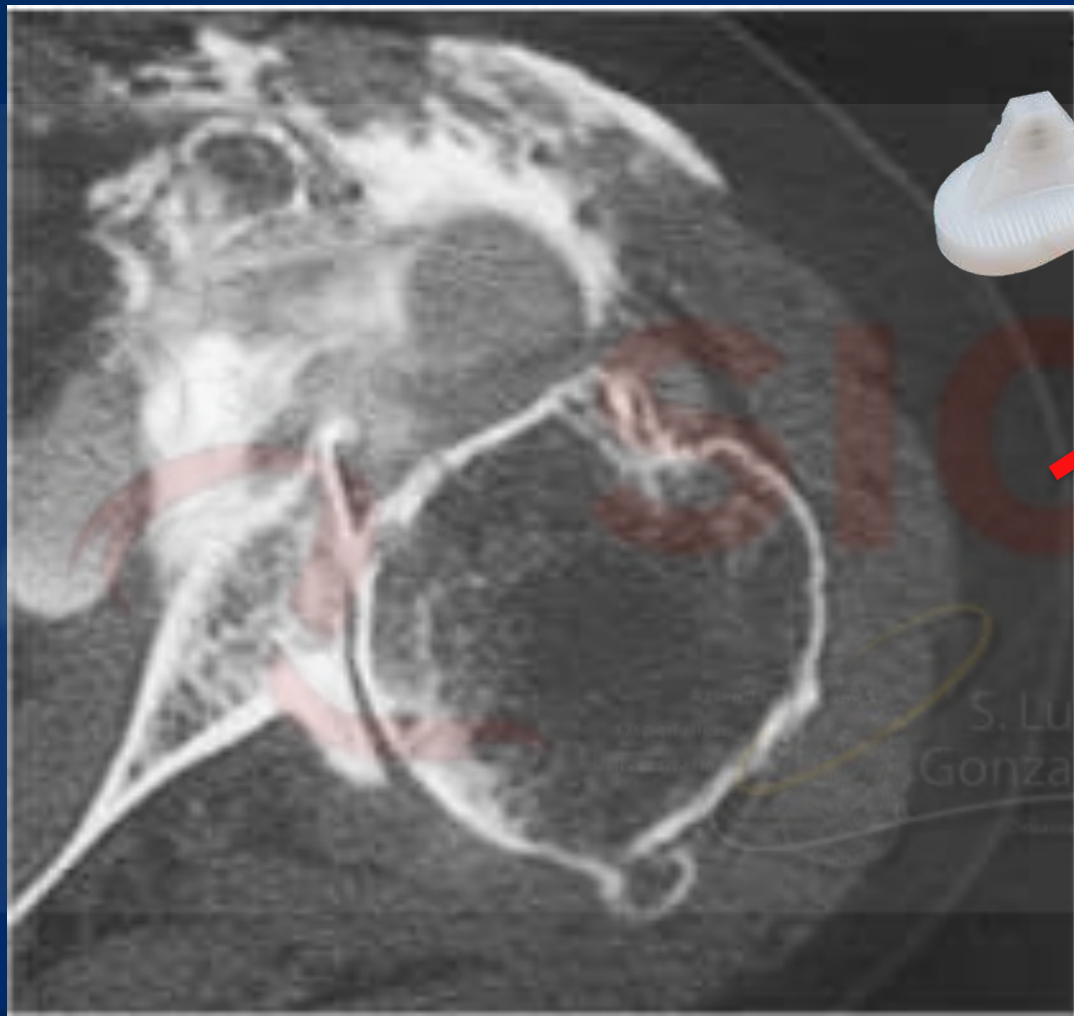

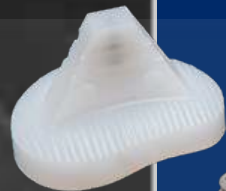

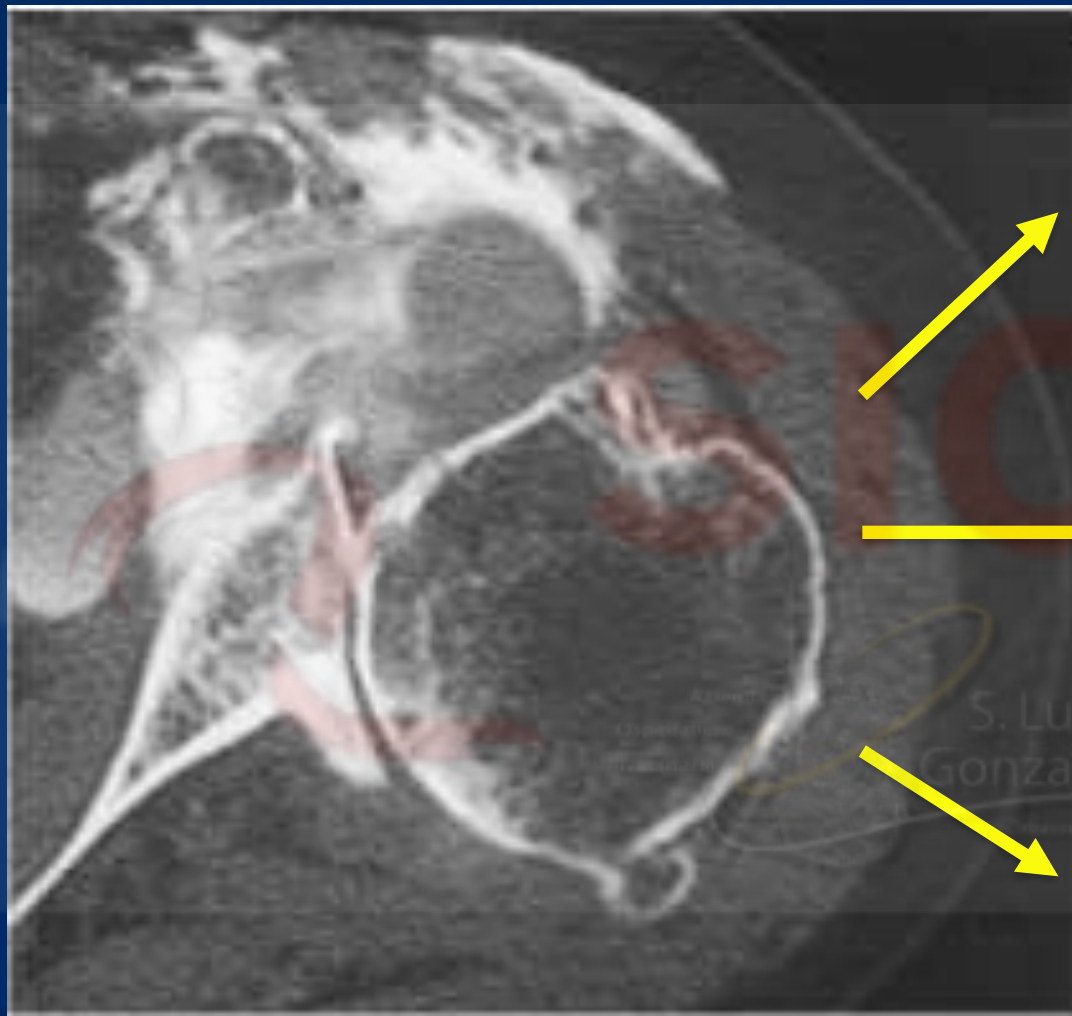

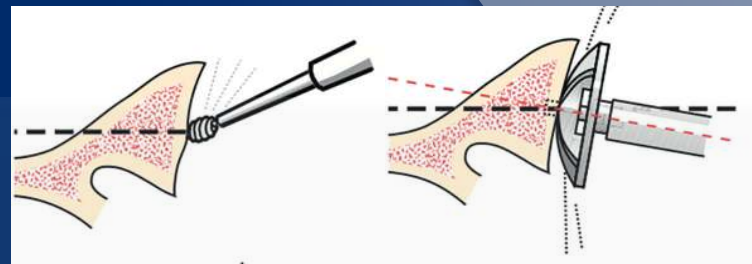

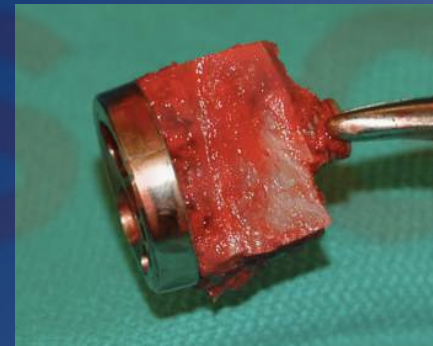

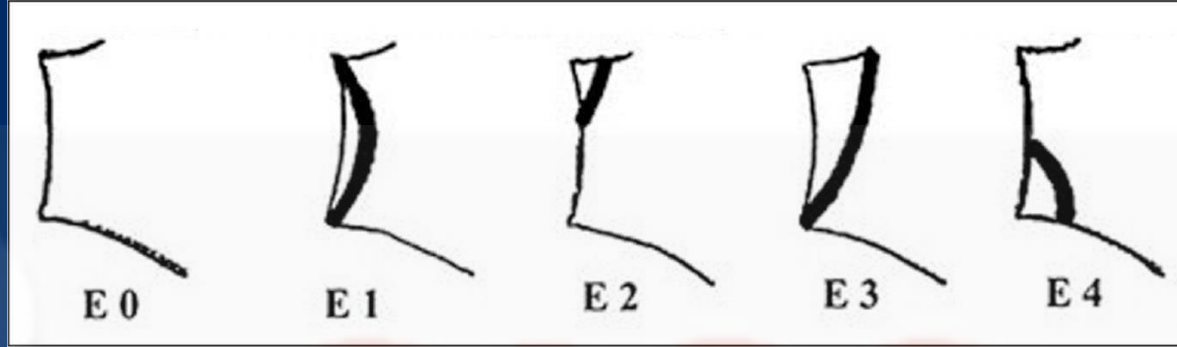

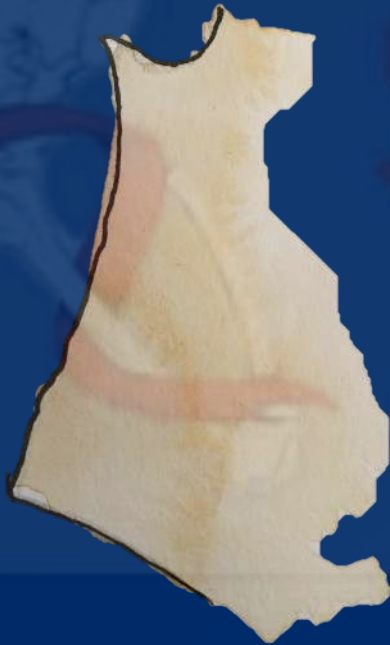

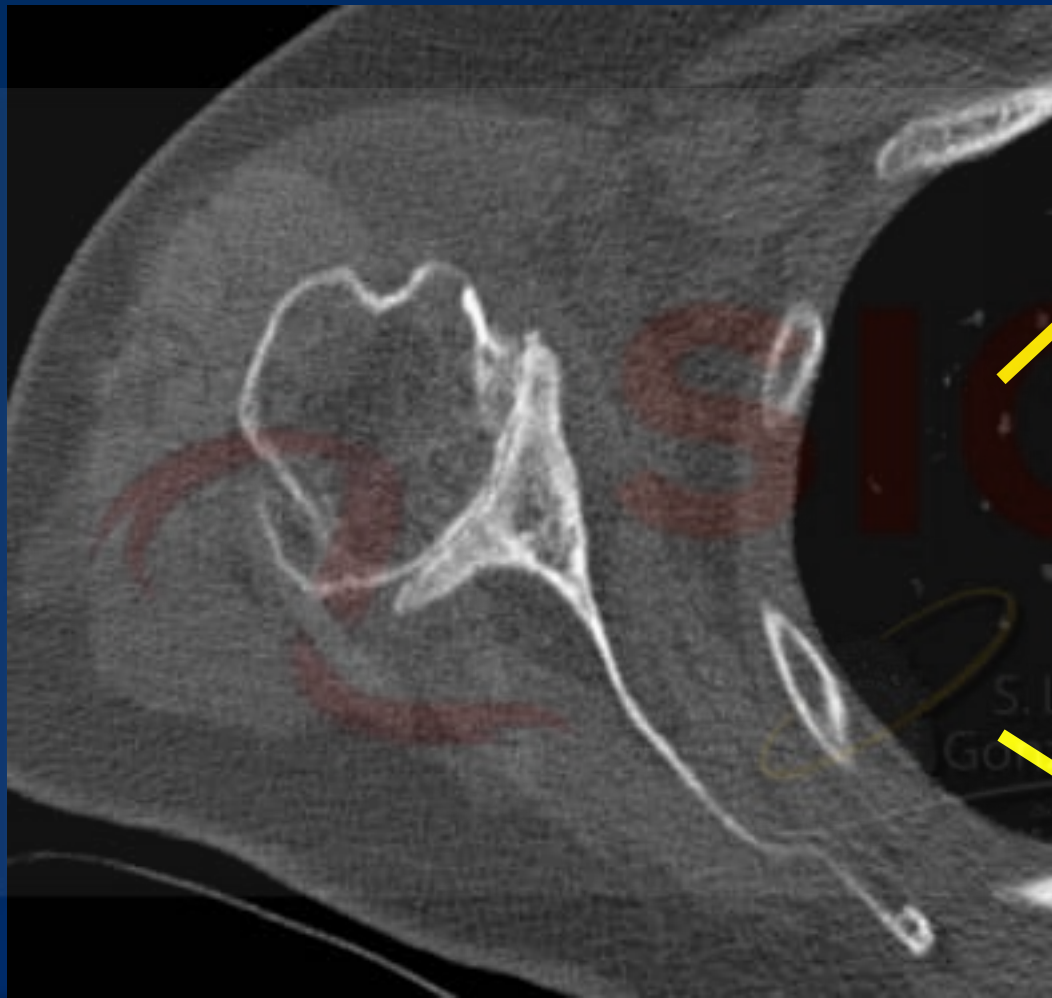

Transverse

Anterior

Glenoid Version = -15.5 degrees
Glenoid Inclination = -5.6 degrees



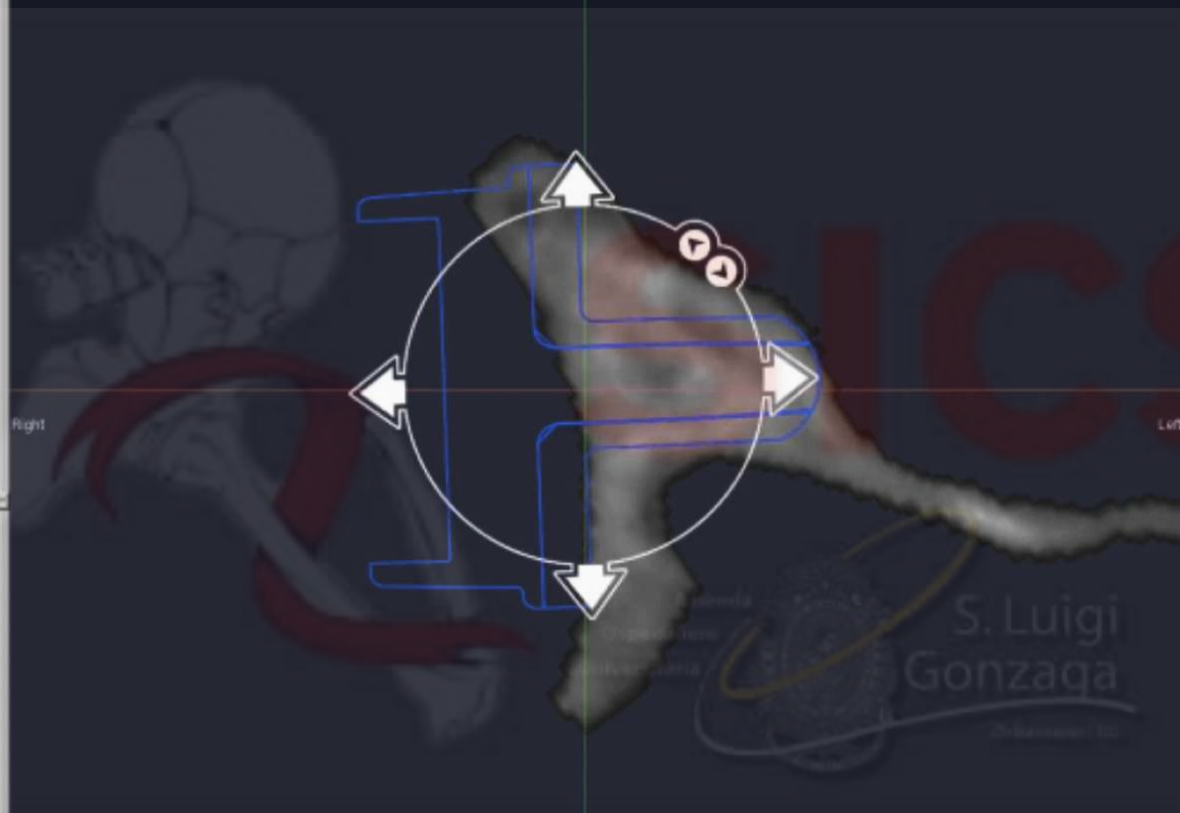

ACI20BR36FC10US

Posterior

Coronal

Superior

Right

Left

Inferior

Sagittal

Superior

Anterior

Posterior

Inferior

Right Left Superior Inferior Anterior Posterior

Orthographic

Chirurgia Protetica di Spalla
Prof. ...



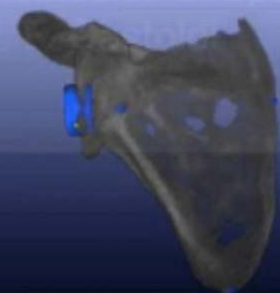

Limiti dell'accesso deltoideo-pettorale

- ◉ The subscapularis tendon has to be detached
- ◉ More difficult humeral dislocation
- ◉ More difficult glenoid exposure
- ◉ Poor view of the posterior structures







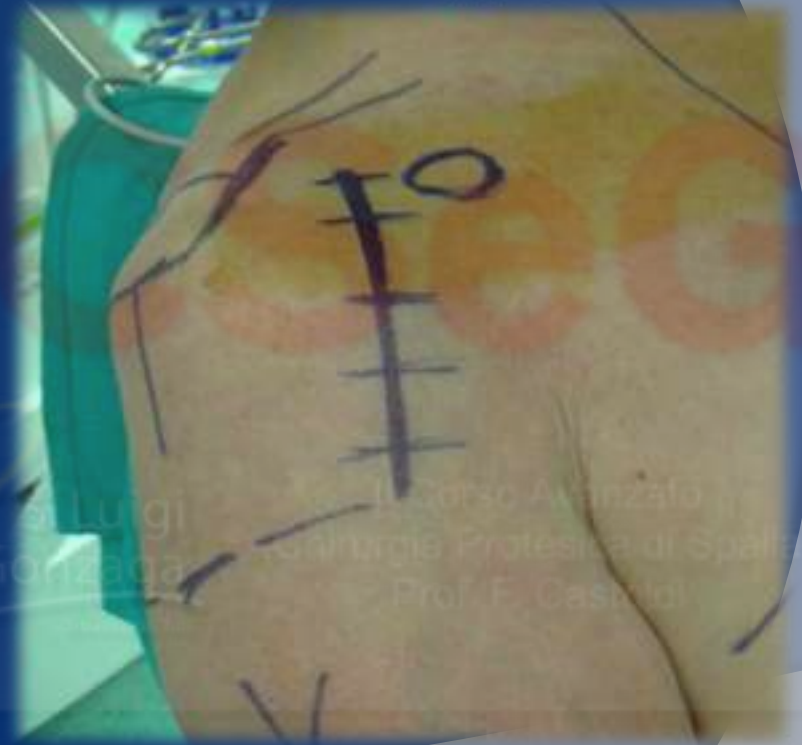

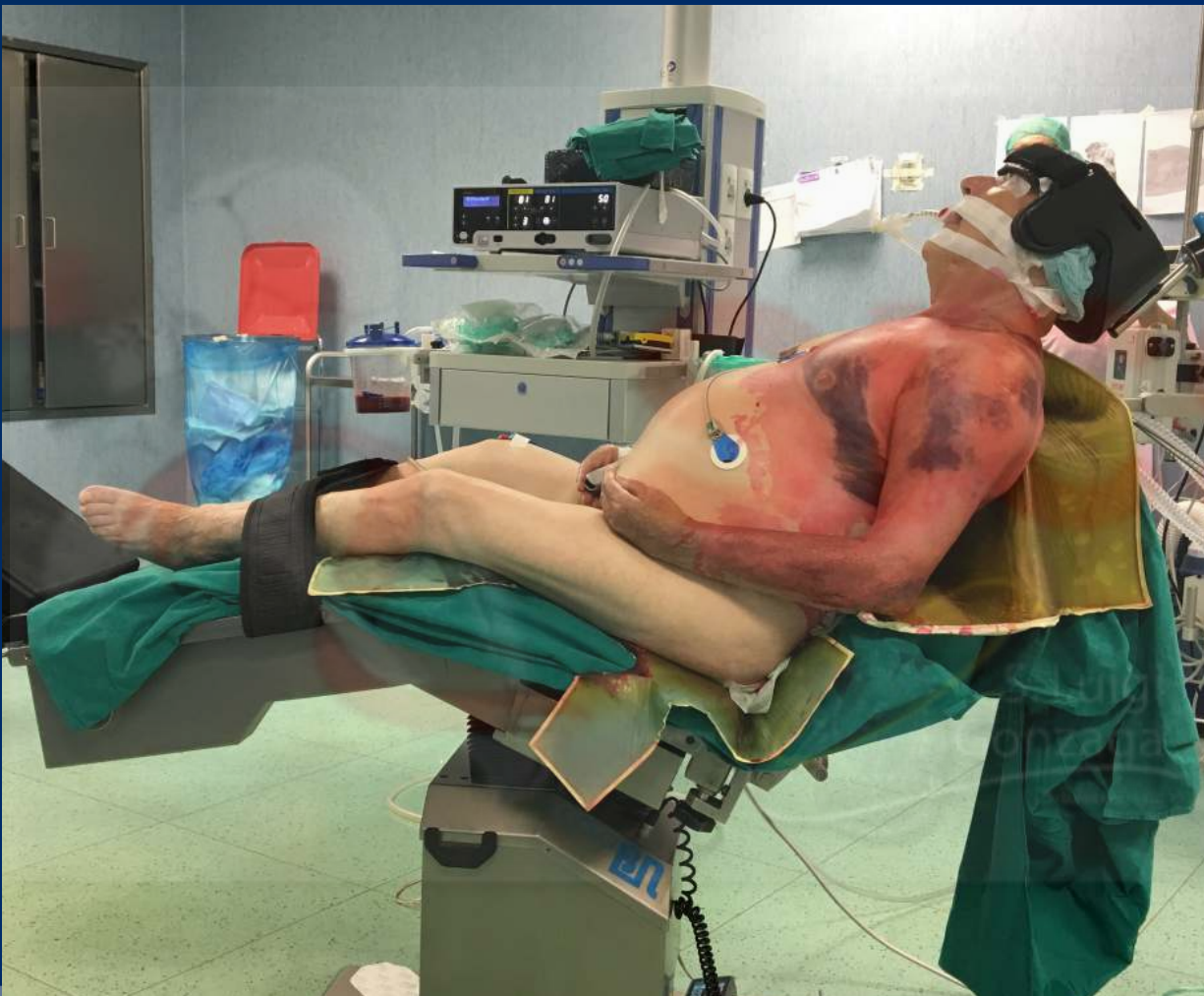

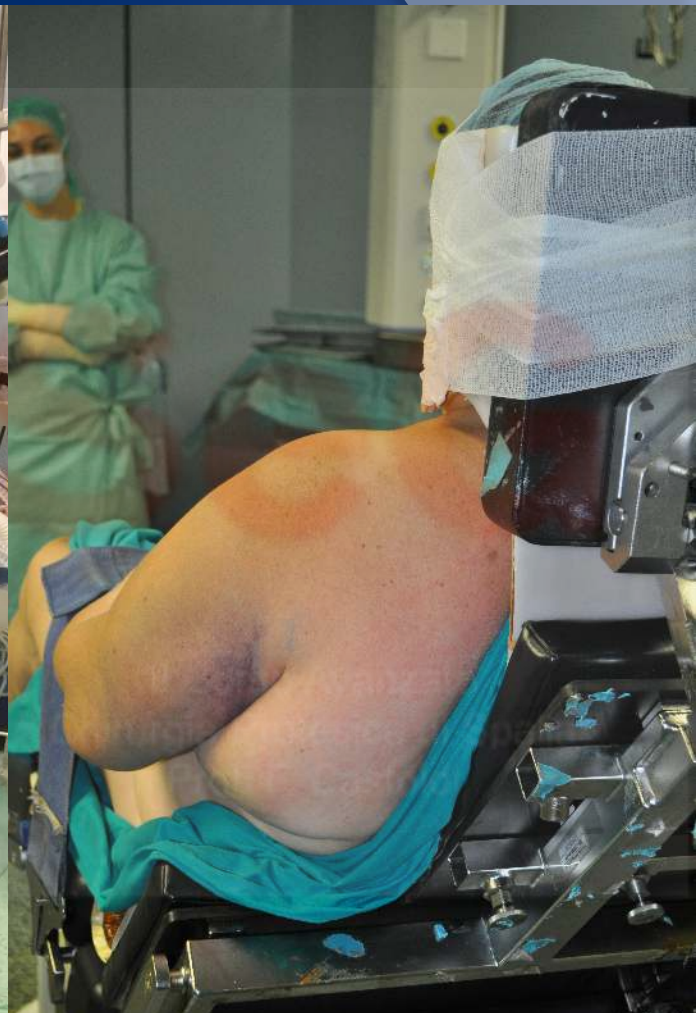

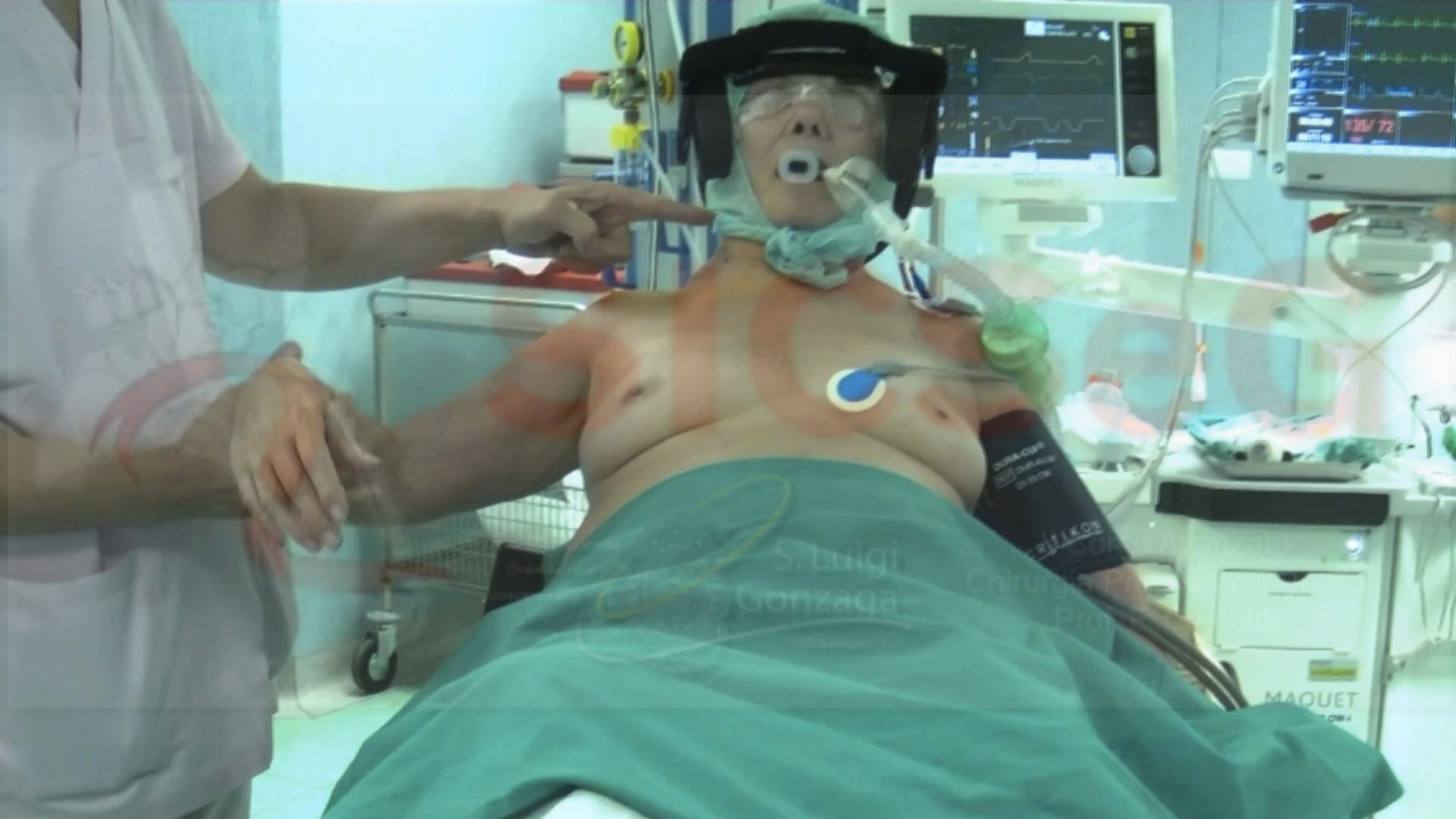

S. Luigi
Gonzaga

Chirurgia
Prof.

MAQUET

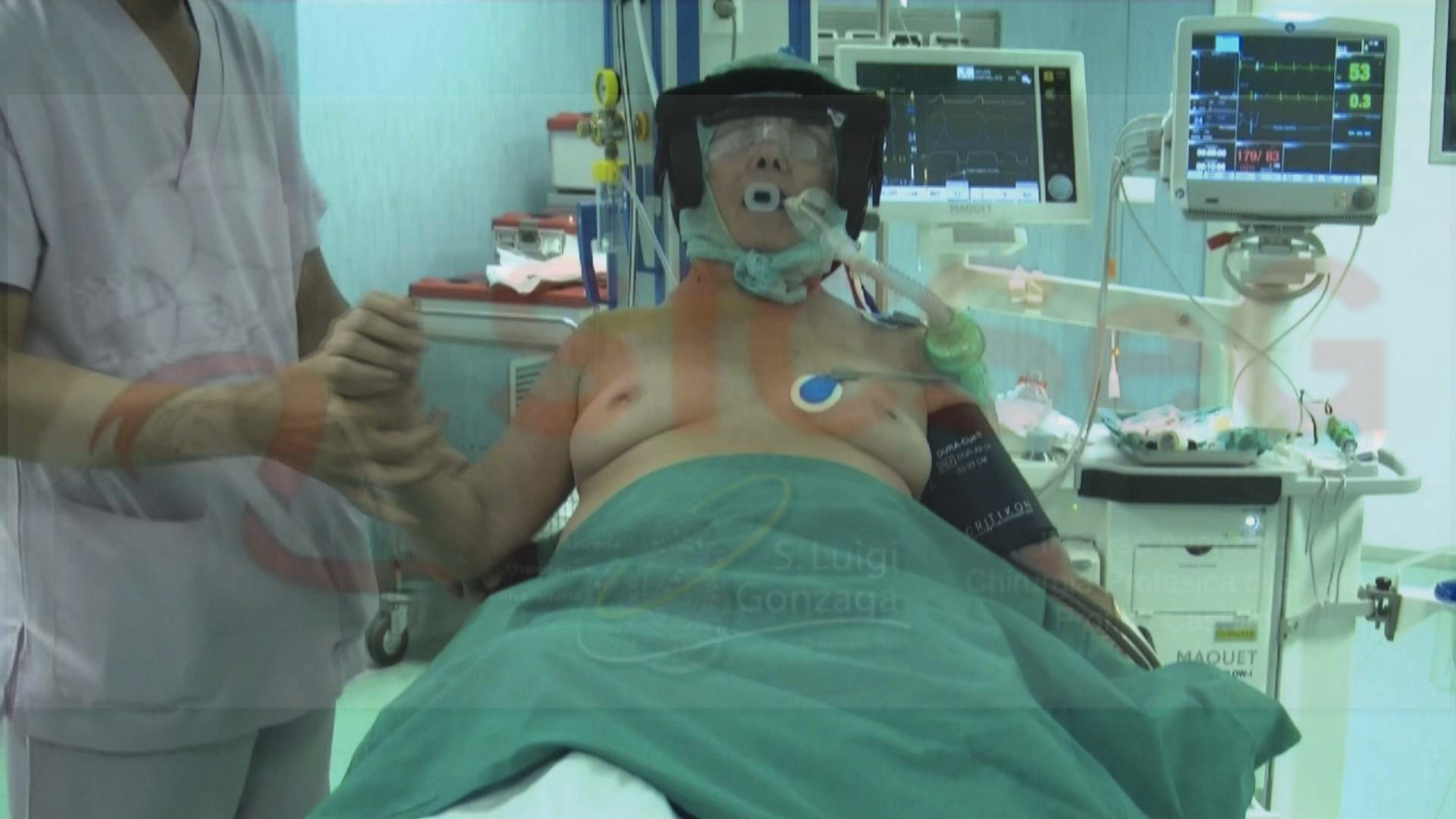

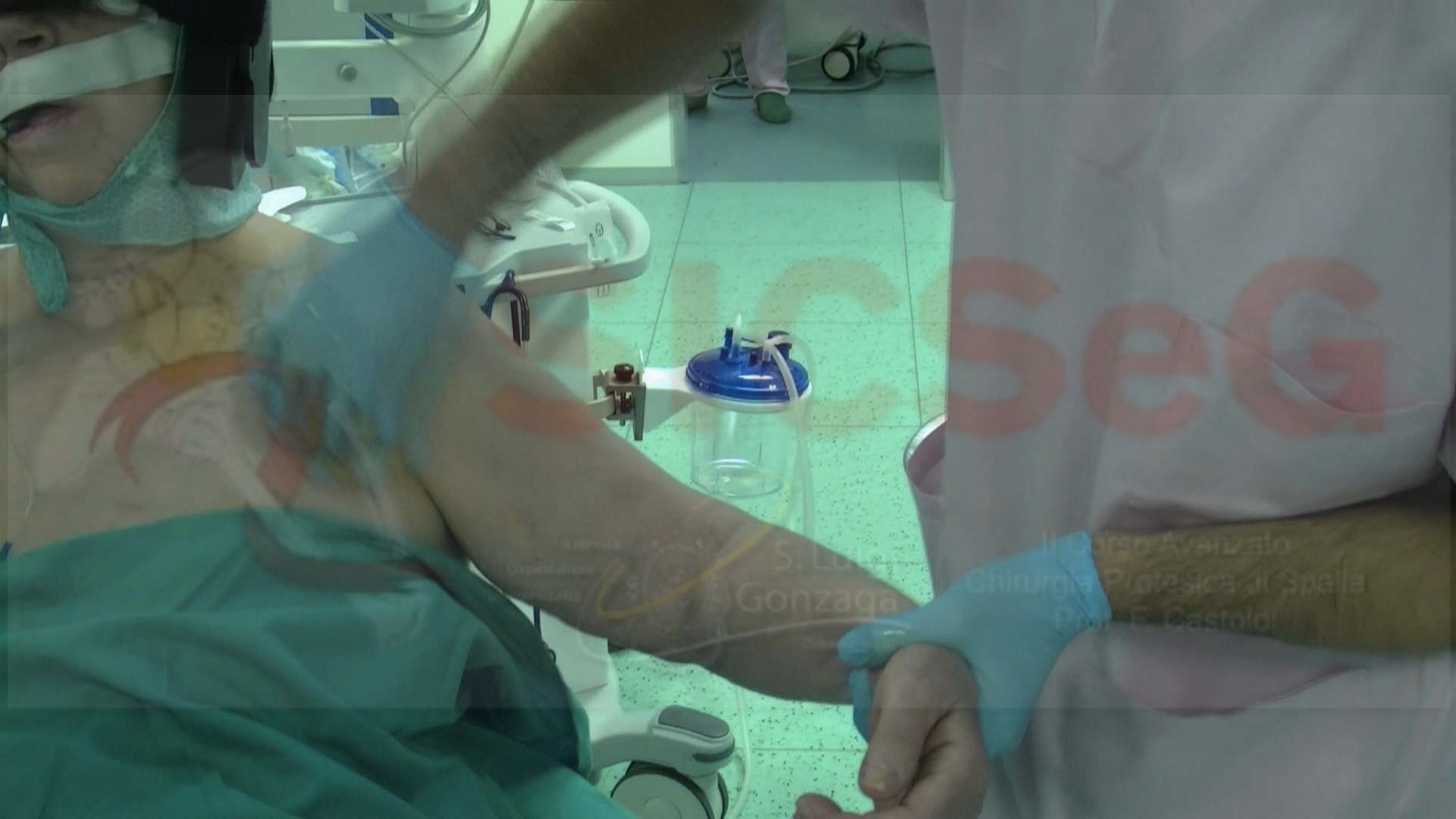

SEG

Il Corso Avanzato
Chirurgia Protetica di Spalla
Prof. E. Castoldi

S. Luigi
Gonzaga



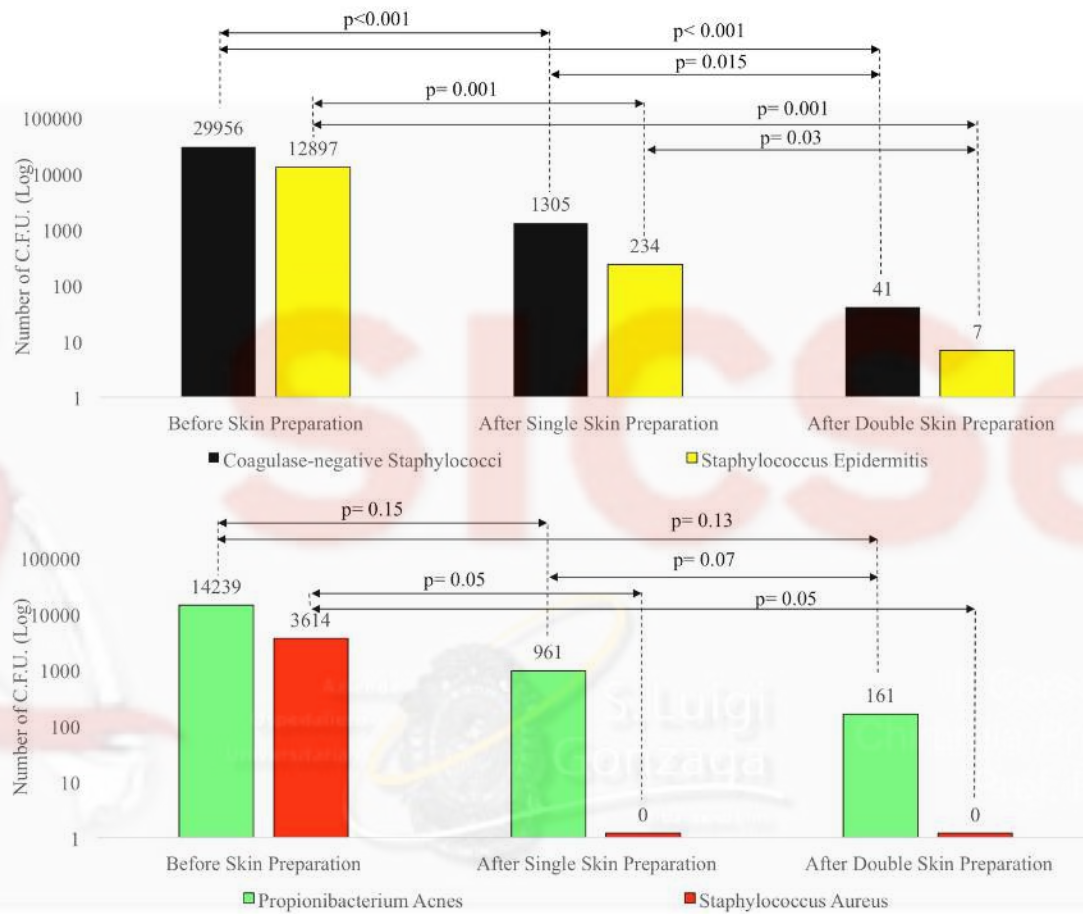

Caschi?



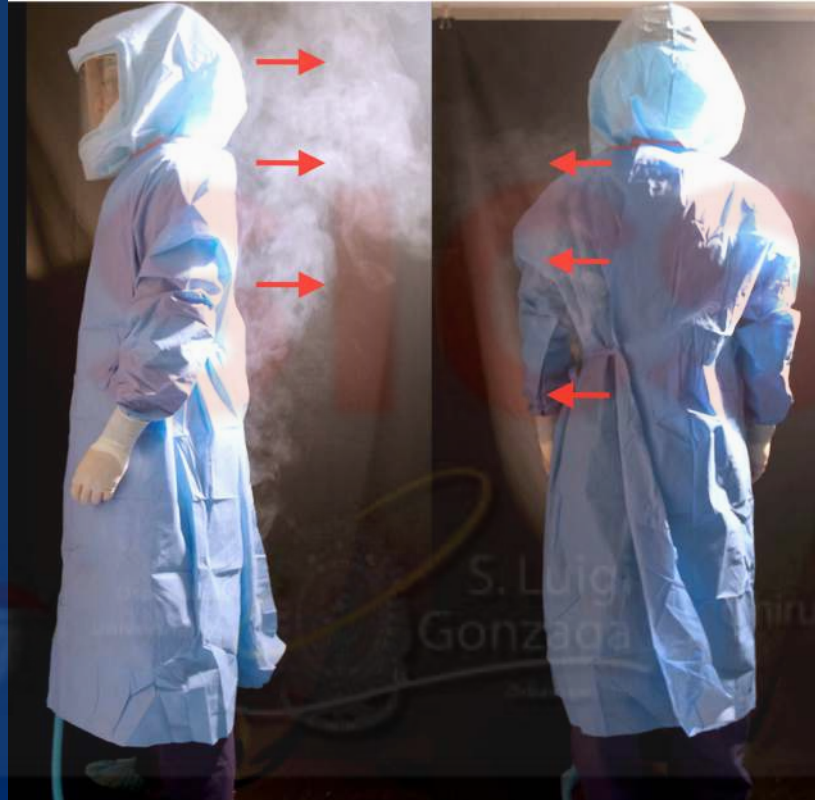

Ling F. (2018) Comparison of air exhausts for surgical body suits (space suit) and the potential for periprosthetic joint infection, Journal of Hospital Infection

Landmarks



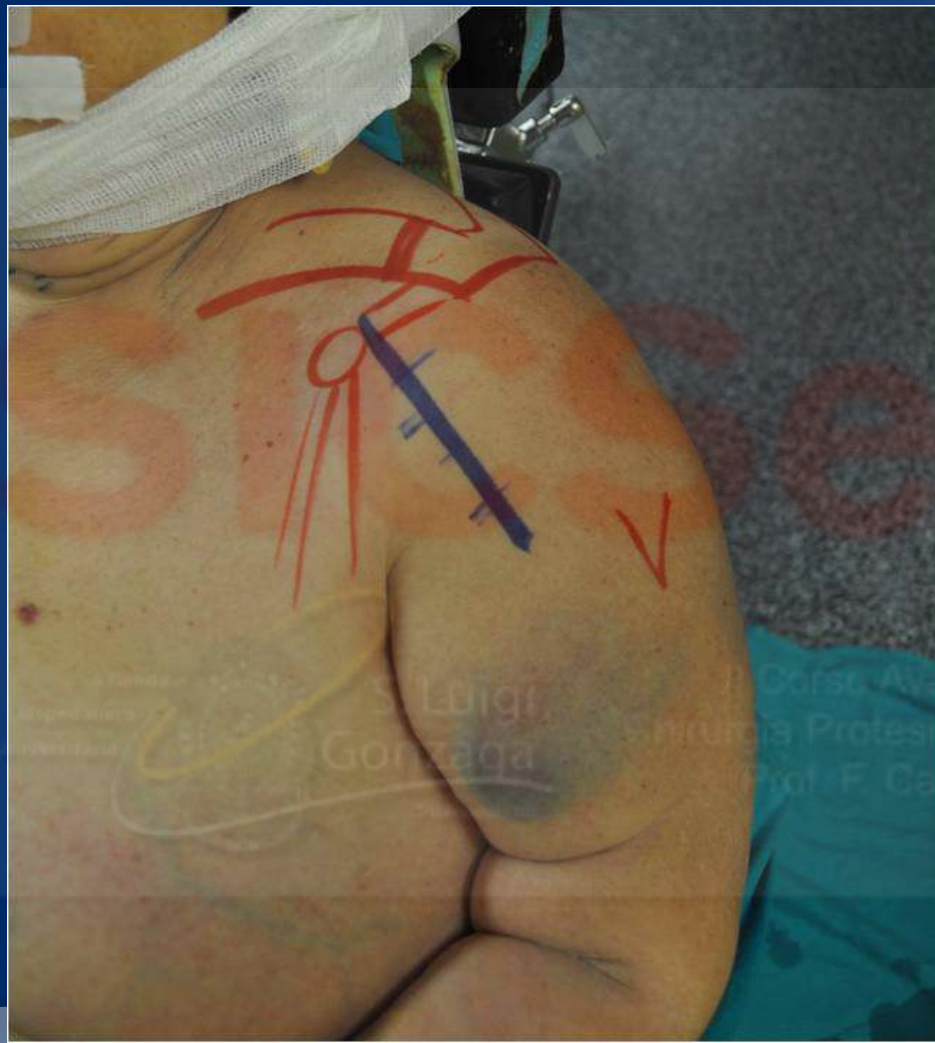

Università degli Studi di Pavia
S. Luigi Gonzaga
Corso Avanzato
Chirurgia Protetica di Spalla
Prof. F. Castoldi

Steril drape



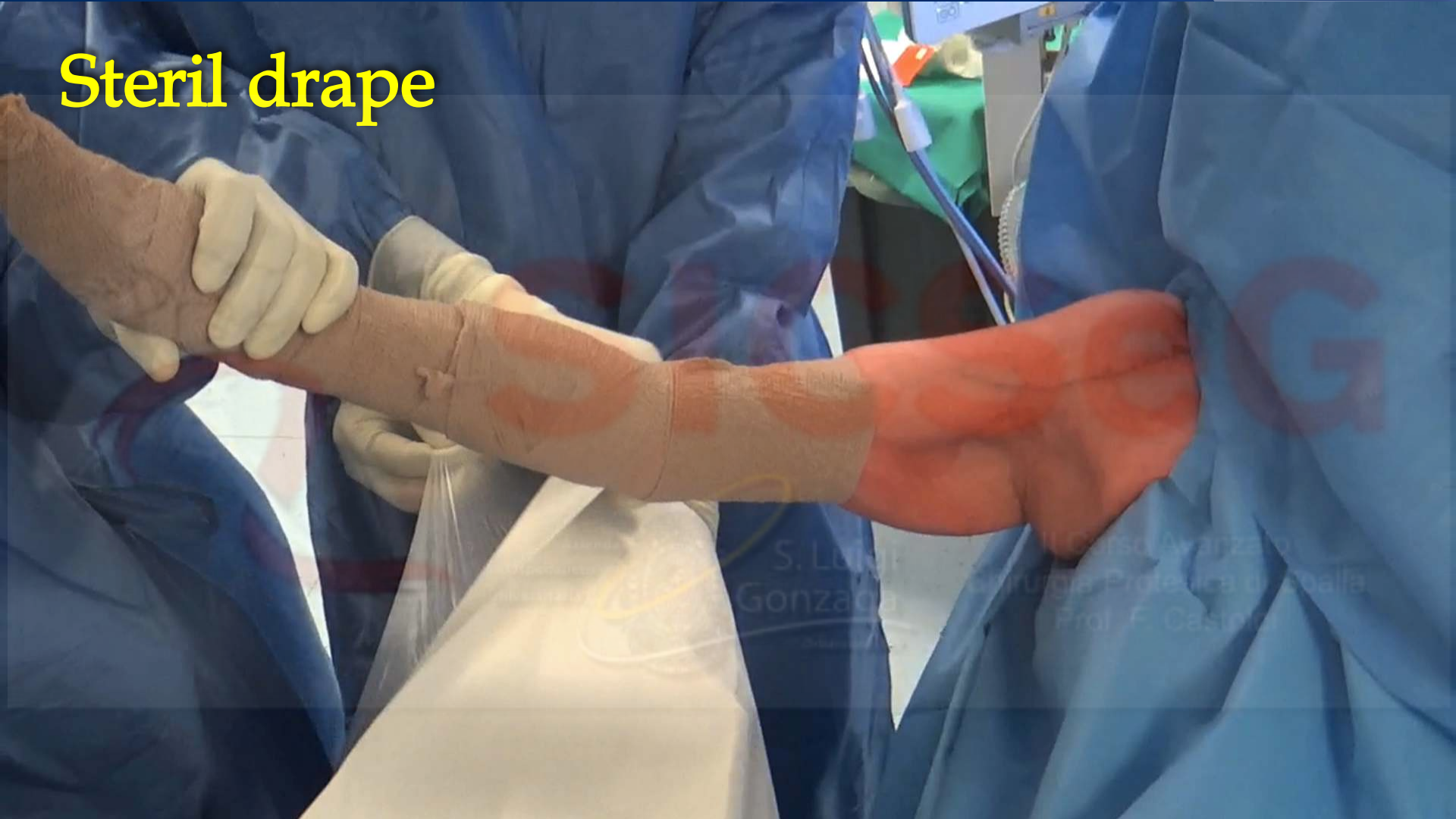

S. Luigi Gonzaga
Corso Avanzato
Chirurgia Protetica di Gamba
Prof. F. Castelli

Retroversione omerale

RETROVERSION

0°



External
rotation



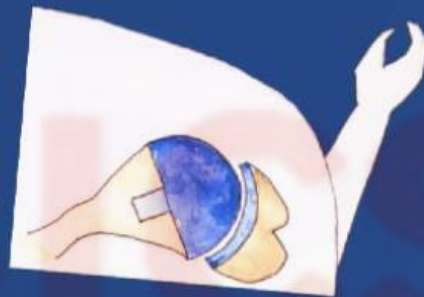

Internal
rotation



30°



1. Counseling preop

- Esigenze funzionali
- Deficit di un particolare tipo di rotazione?
- Condizioni dell'arto controlaterale



Il Corso Avanzato
Chirurgia Protesica di Spalla
Prof. F. Castoldi

2. ROM preop



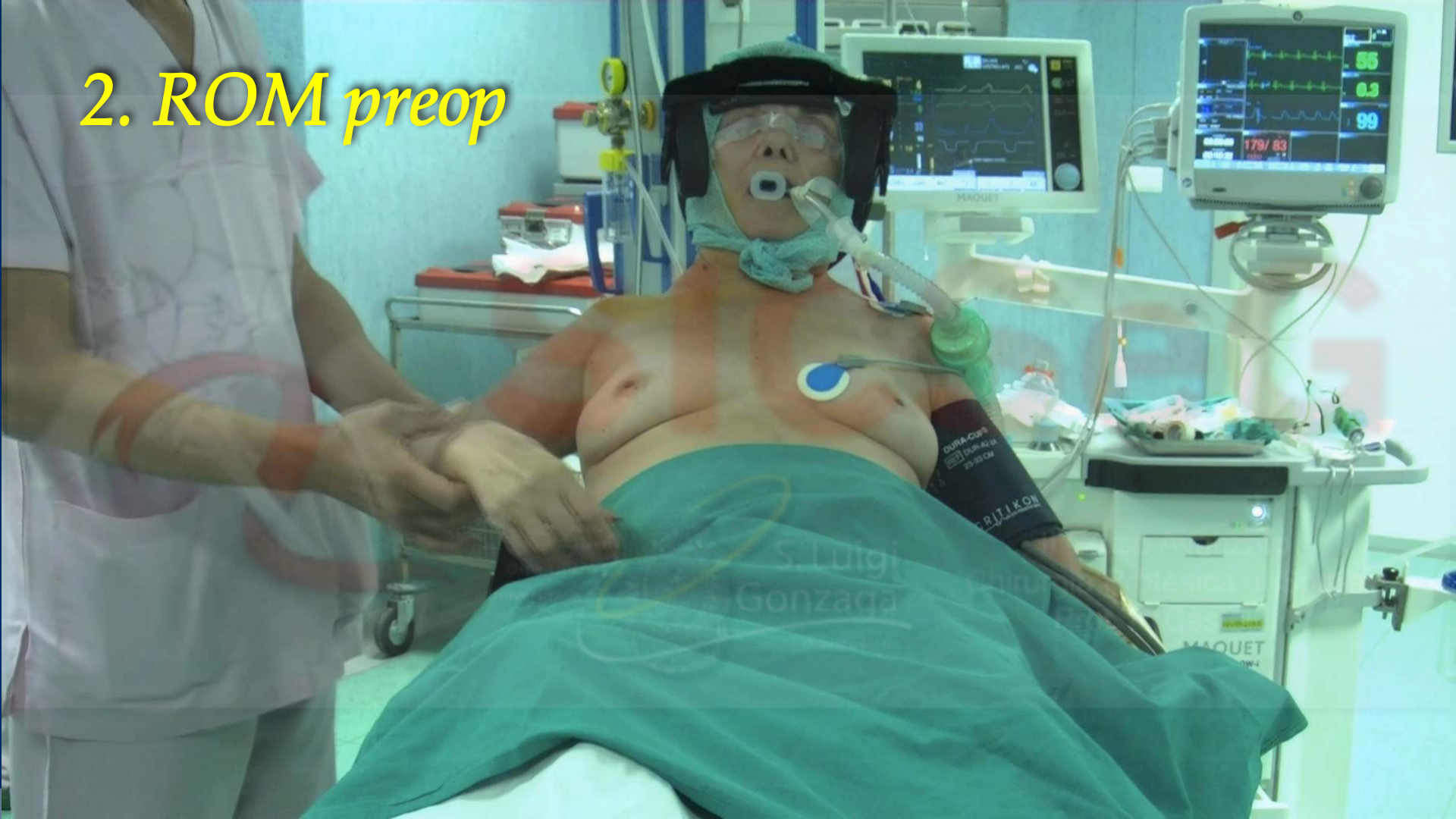

3. Valutazione versione intraop

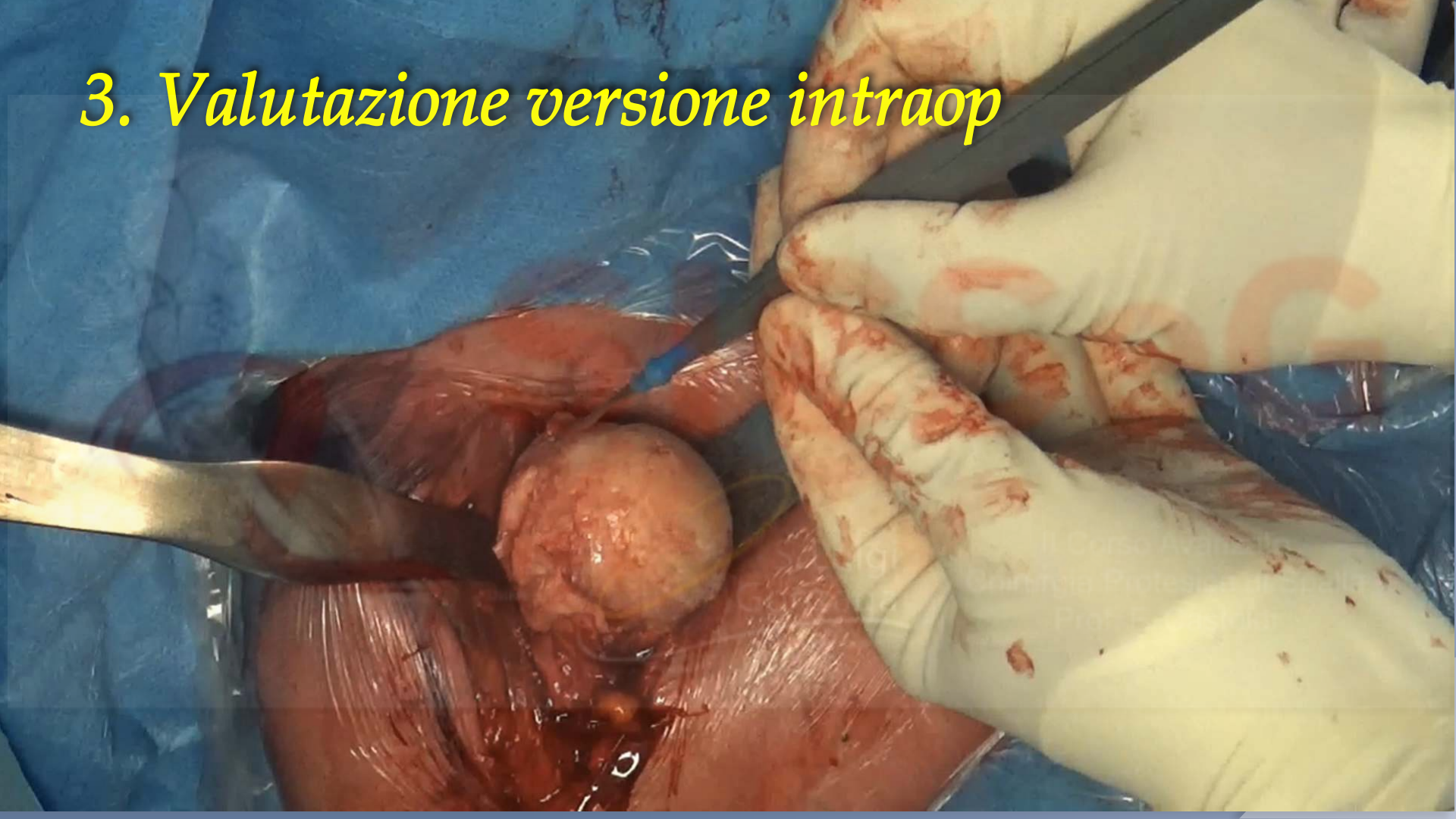

Retrattori – Esposizione omero



S. Luigi
Gonzaga

Il Corso Avanzato
Chirurgia Protesica di Spalla
Prof. F. Castoldi





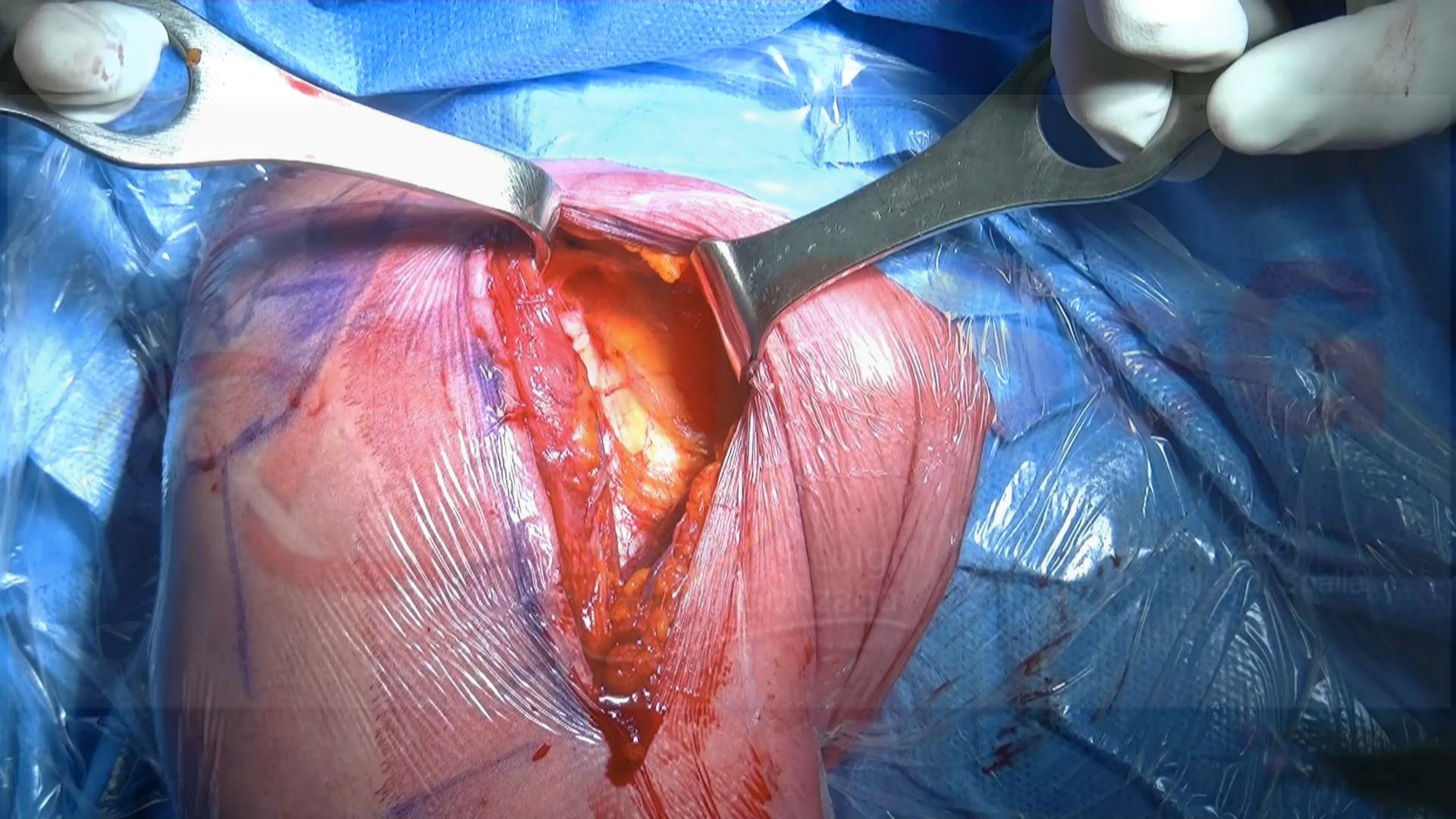

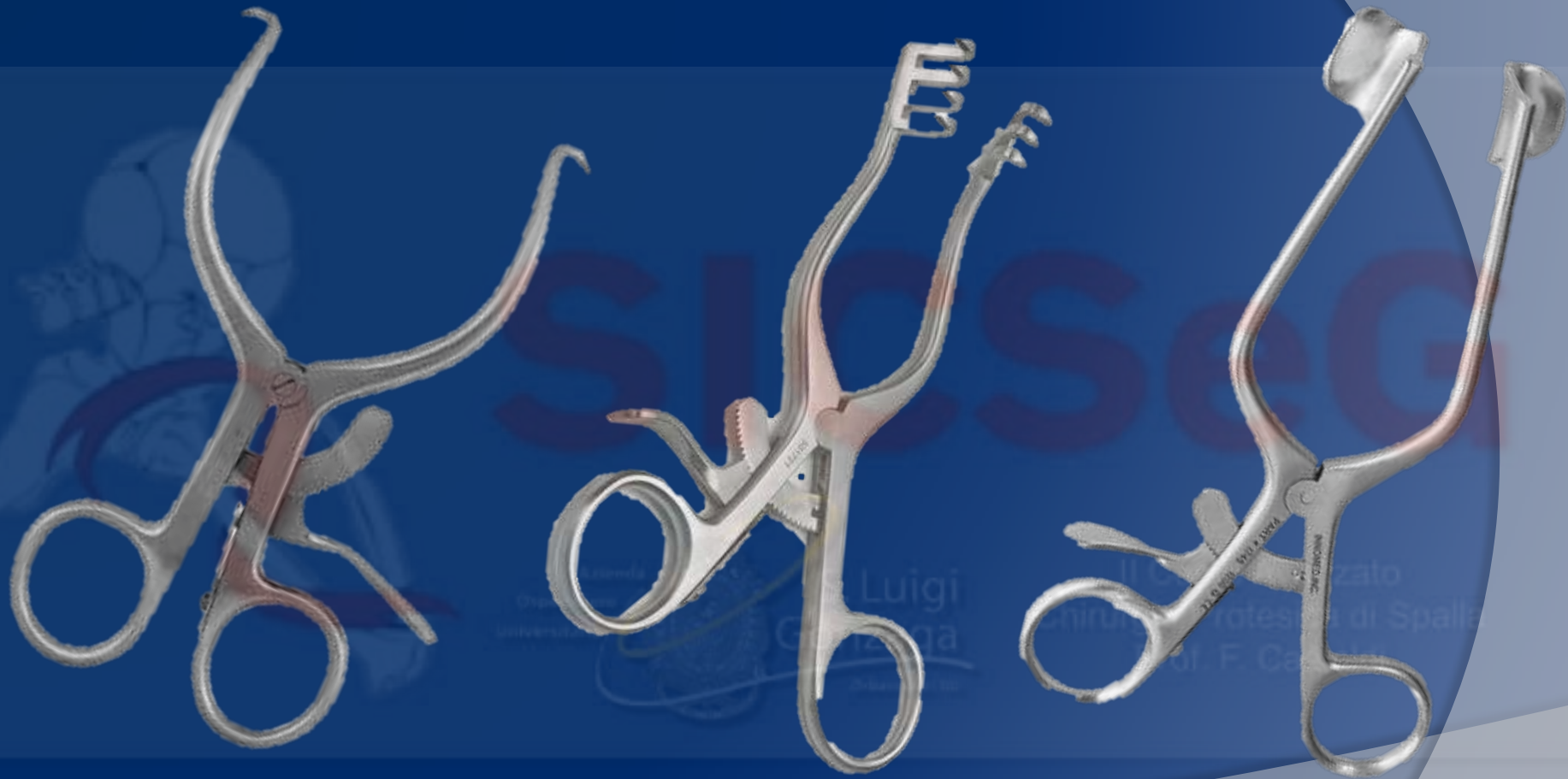

Avanzato
Protesi di Spalla
Prof. F. Castoldi

Retrattori – Esposizione glena



Il Corso Avanzato
Chirurgia Protesica di Spalla
Prof. F. Castoldi



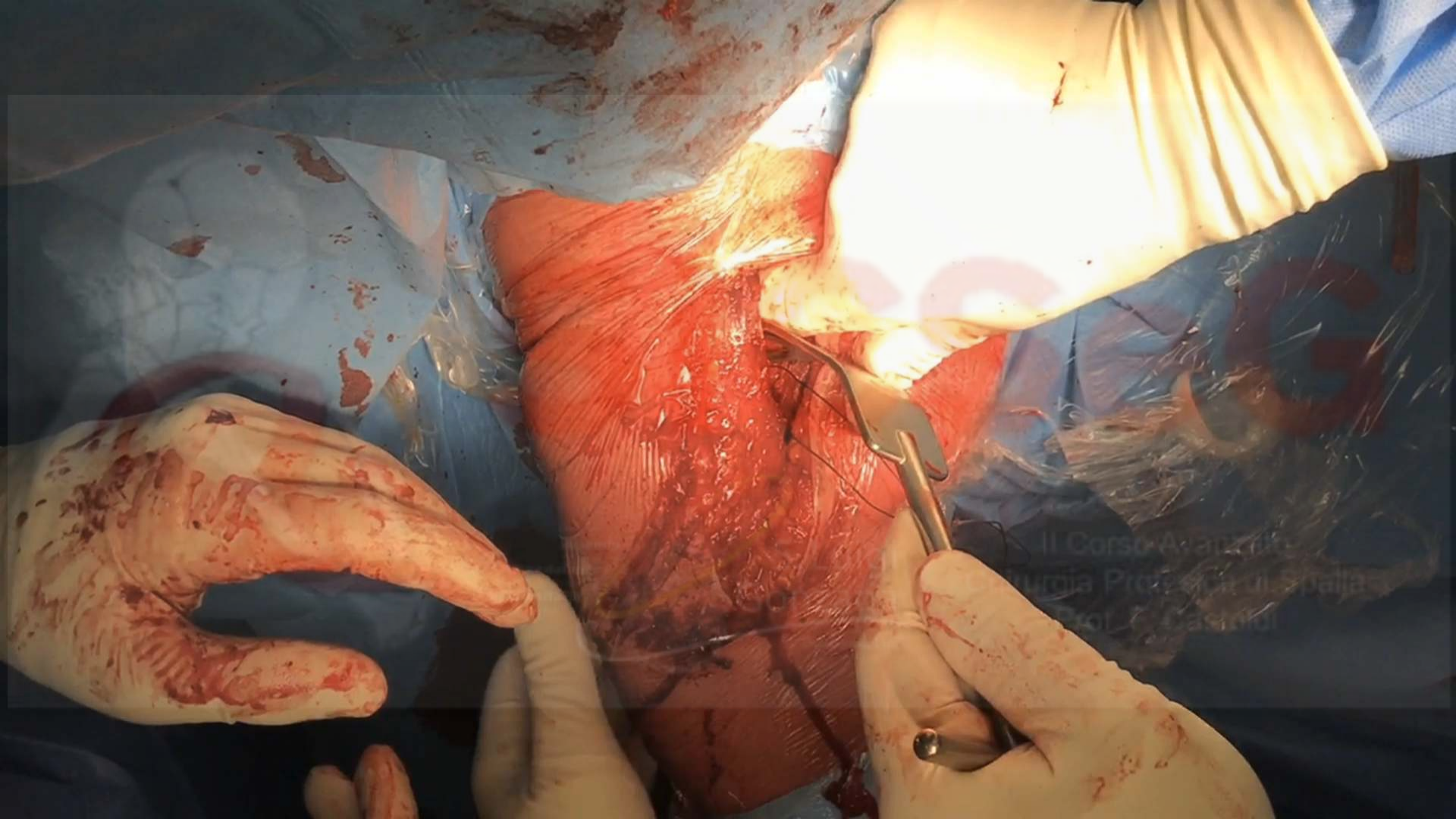

Il Corso Avanzato di
Chirurgia Proctologica e di Spalla
Prof. C. Casanovi

enrico.bellato@unito.it



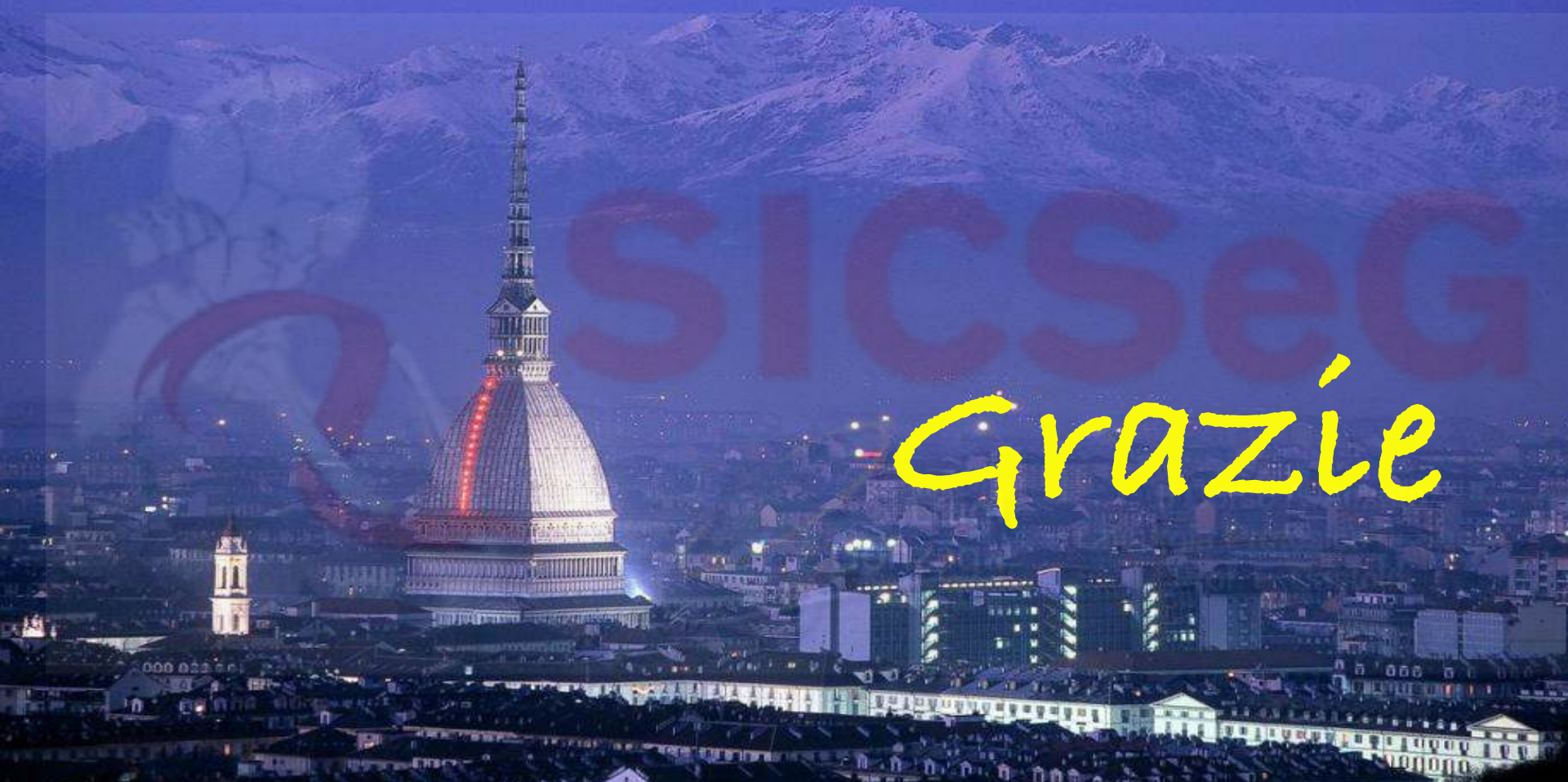

SICS eG

Grazie